V2094



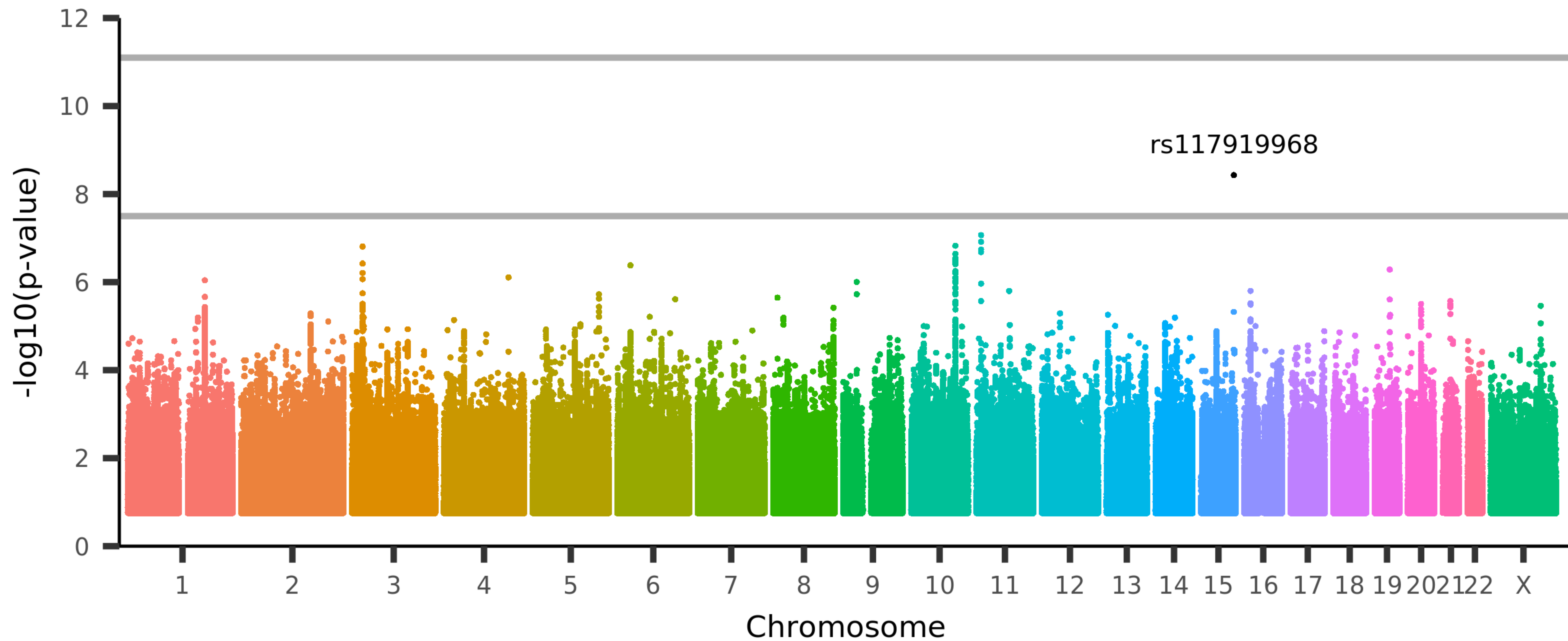

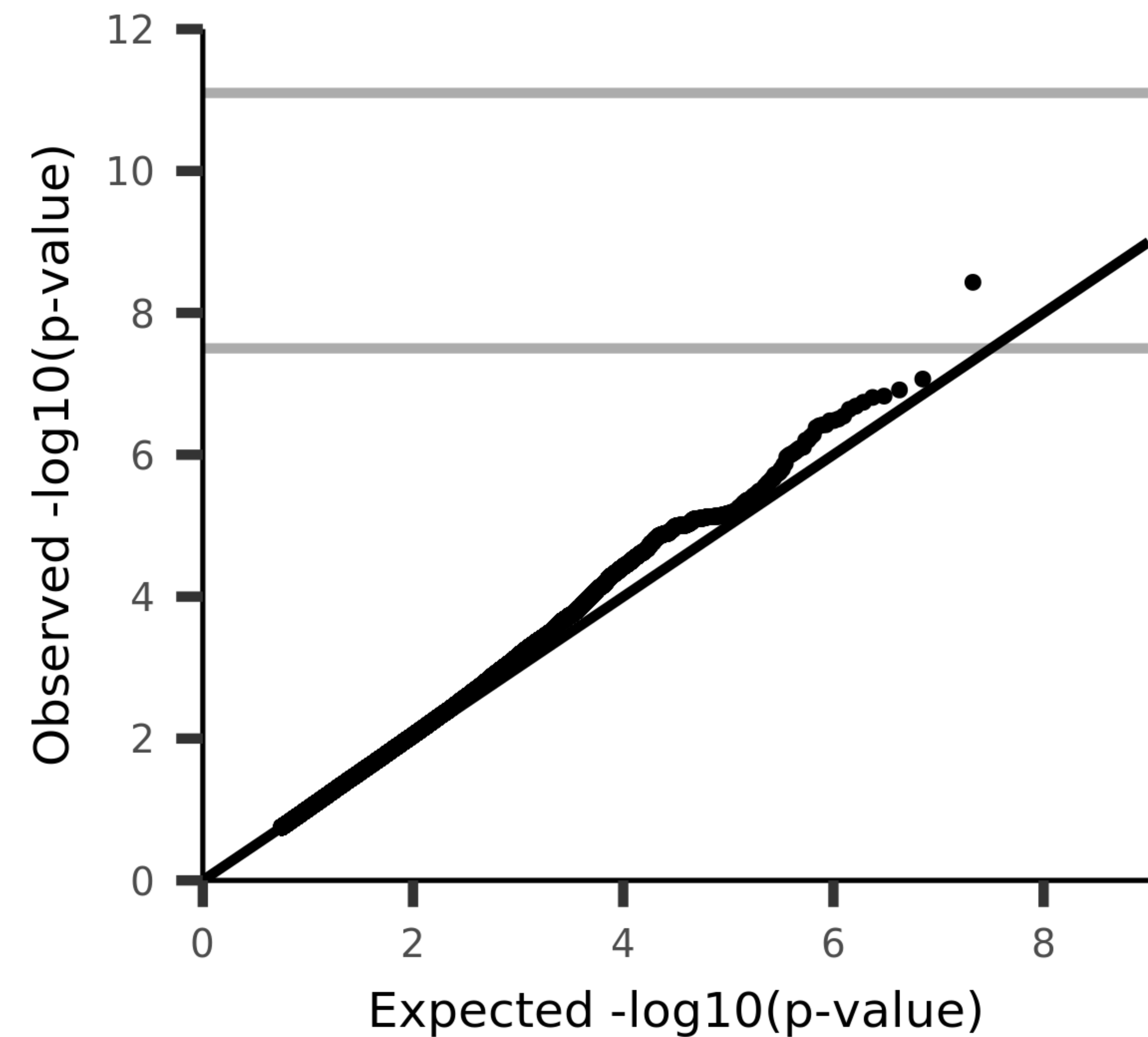

UKB_ID 25482, (IDP_dMRI_TBSS_ISOVF_Superior_fronto-occipital_fasciculus_R)

Mean ISOVF (isotropic or free water volume fraction) in superior fronto-occipital fasciculus (right) on FA (fractional anisotropy) skeleton (from dMRI)