V2061



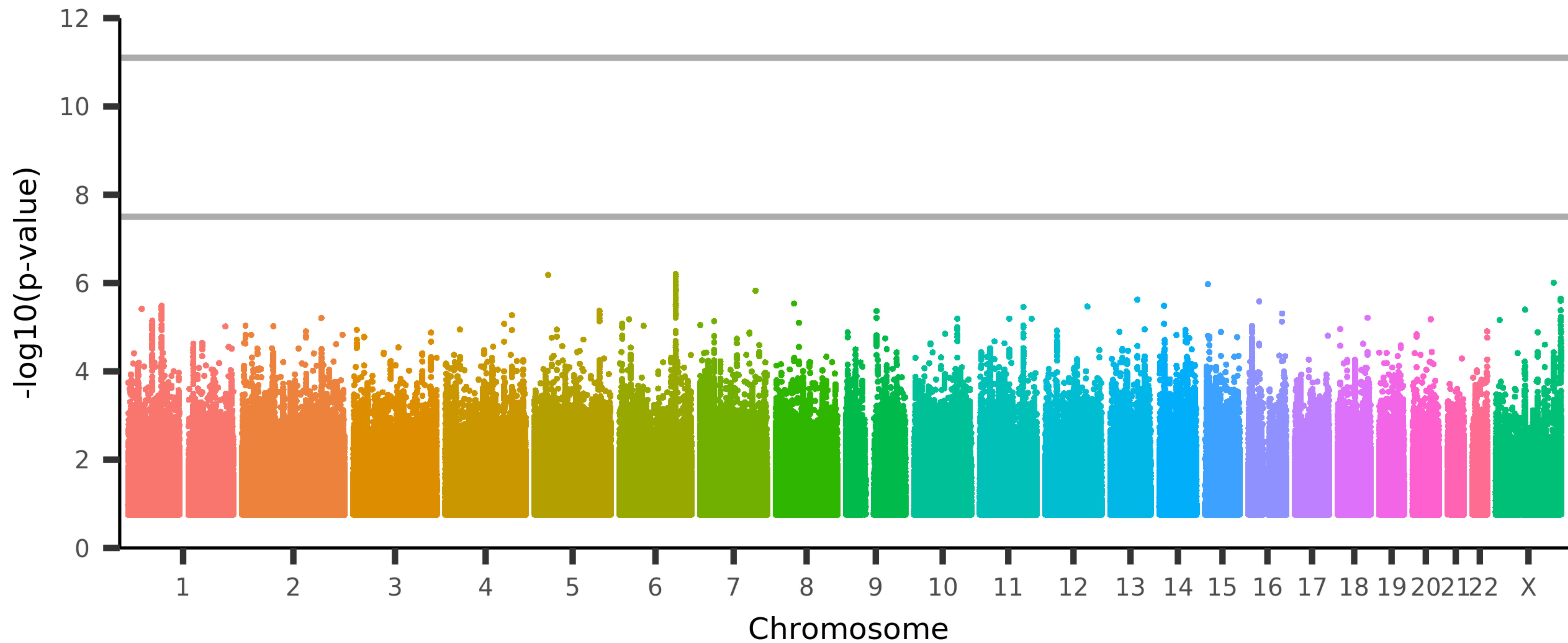

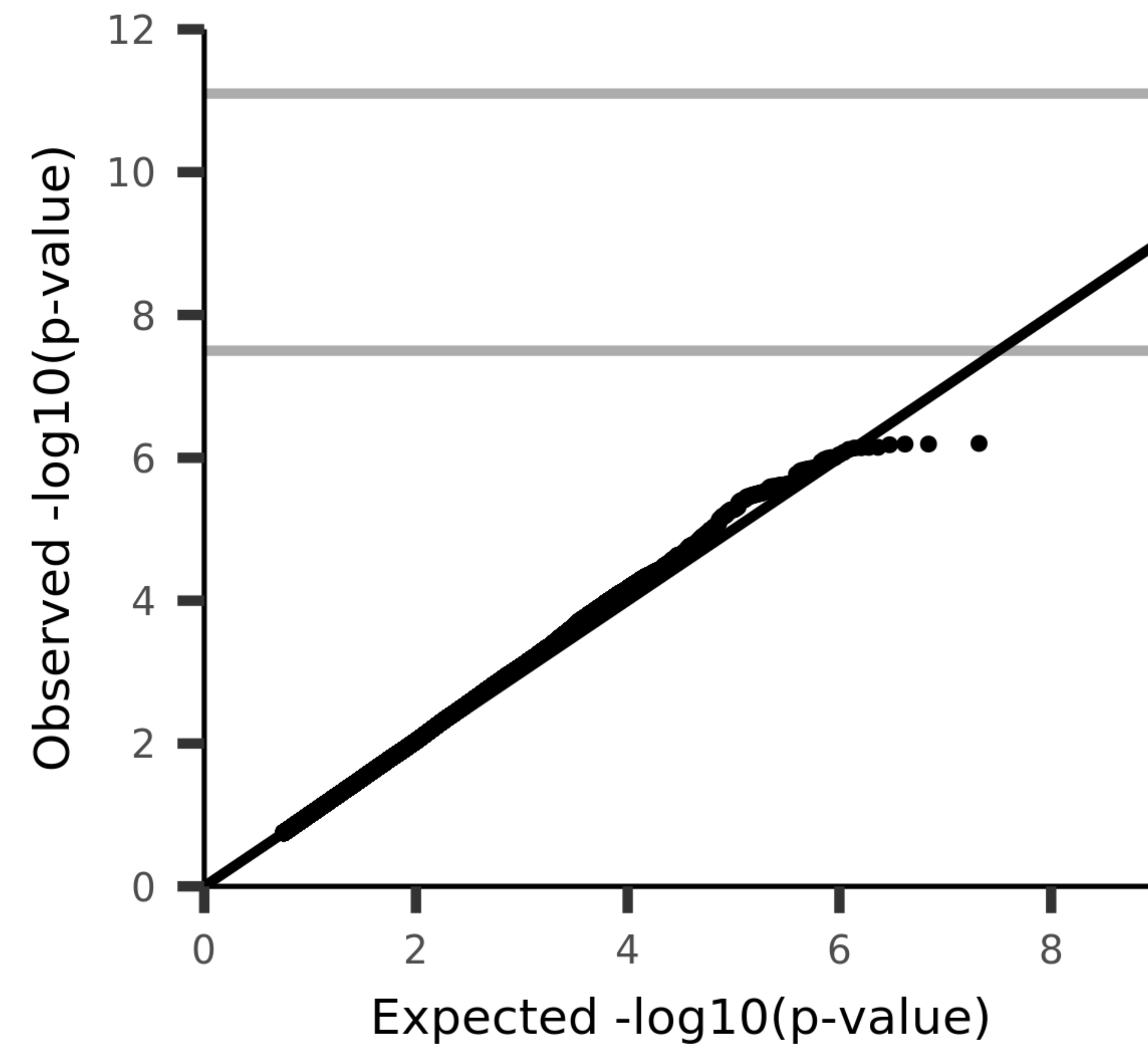

UKB_ID 25449, (IDP_dMRI_TBSS_ISOVF_Medial_lemniscus_L)

Mean ISOVF (isotropic or free water volume fraction) in medial lemniscus (left) on FA (fractional anisotropy) skeleton (from dMRI data)