V1901



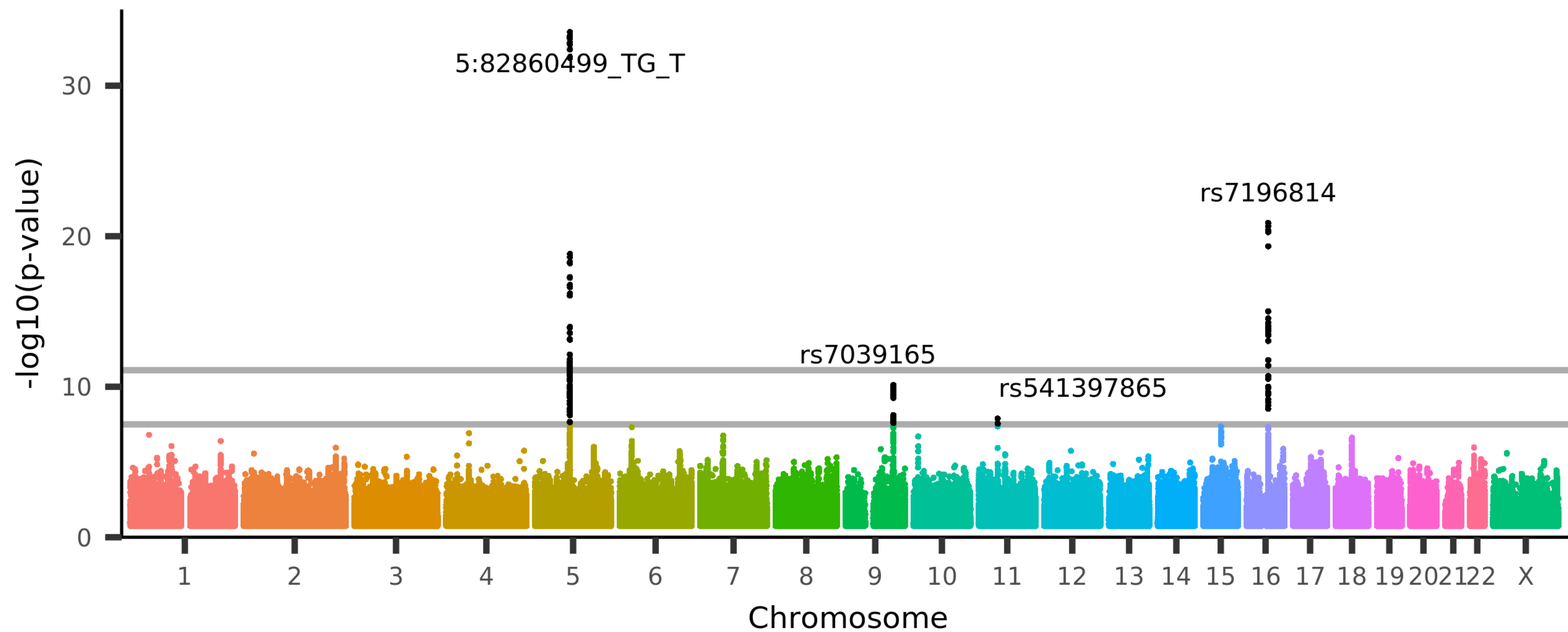

UKB_ID 25649, (IDP_dMRI_ProbtrackX_L3_unc_r)
Weighted-mean L3 in tract right uncinate fasciculus (from dMRI data)

