V1892



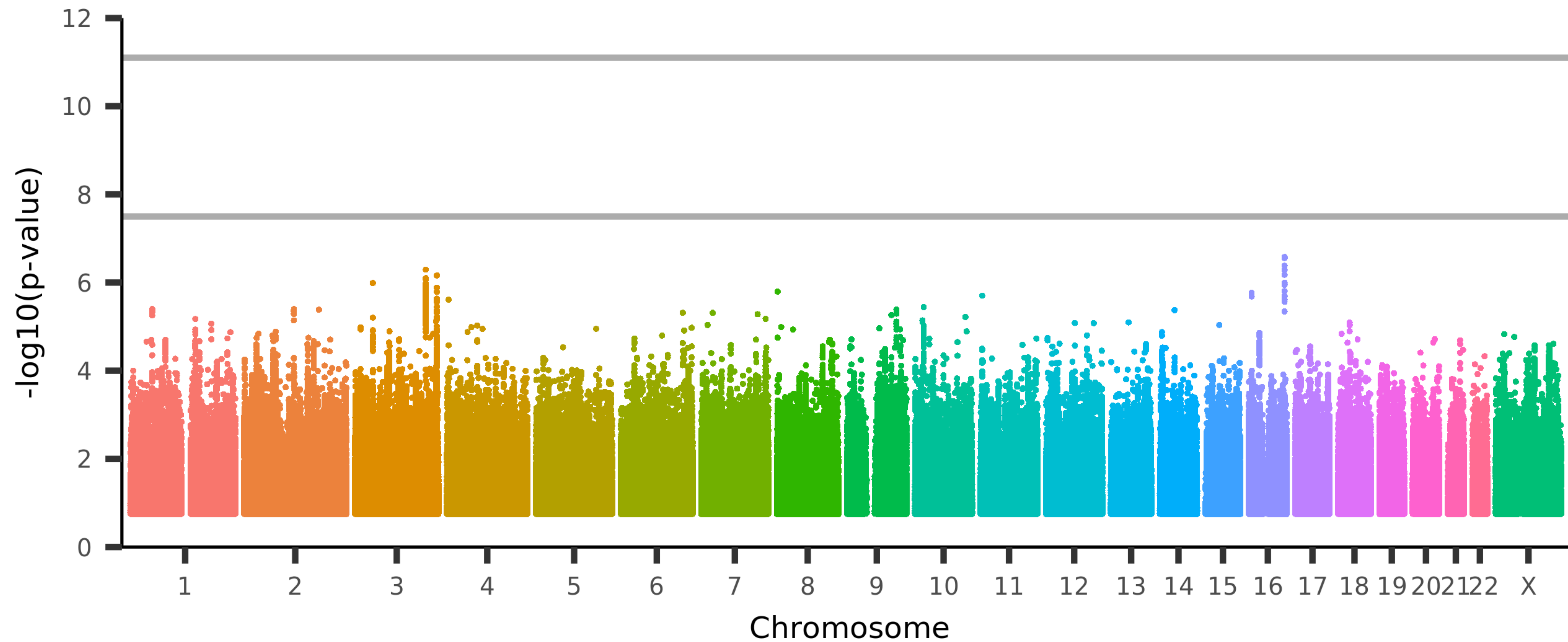

UKB_ID 25640, (IDP_dMRI_ProbtrackX_L3_ml_l)
Weighted-mean L3 in tract left medial lemniscus (from dMRI data)

