V1889



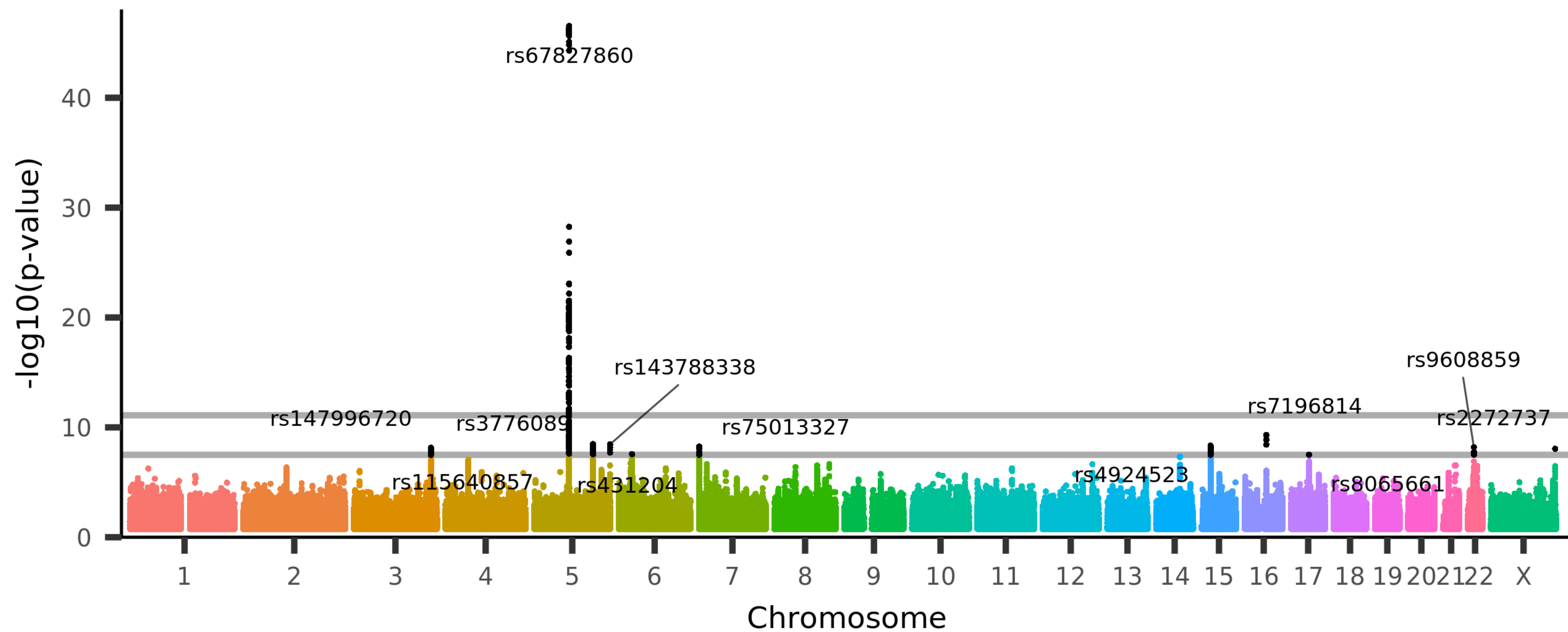

UKB_ID 25637, (IDP_dMRI_ProbtrackX_L3_ilf_I)
Weighted-mean L3 in tract left inferior longitudinal fasciculus (from dMRI data)

