V1888



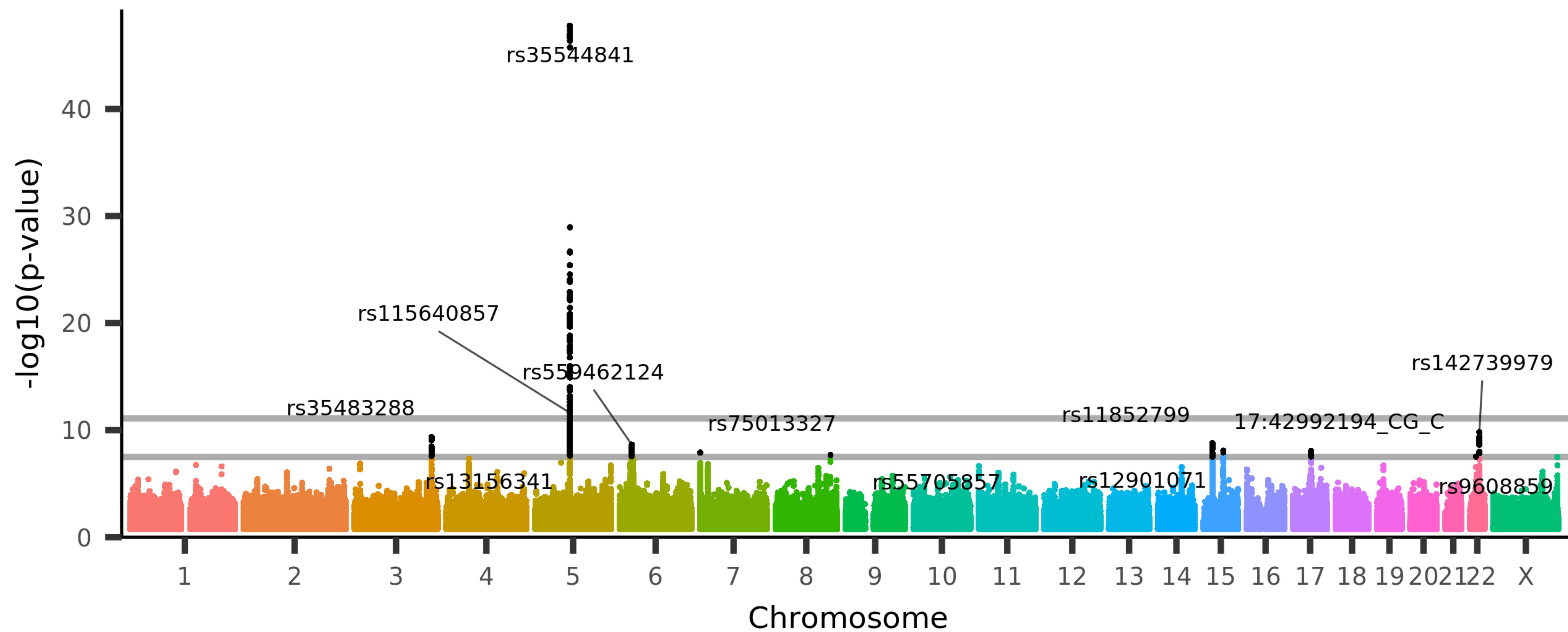

UKB_ID 25636, (IDP_dMRI_ProbtrackX_L3_ifo_r)
Weighted-mean L3 in tract right inferior fronto-occipital fasciculus (from dMRI data)

