V1861



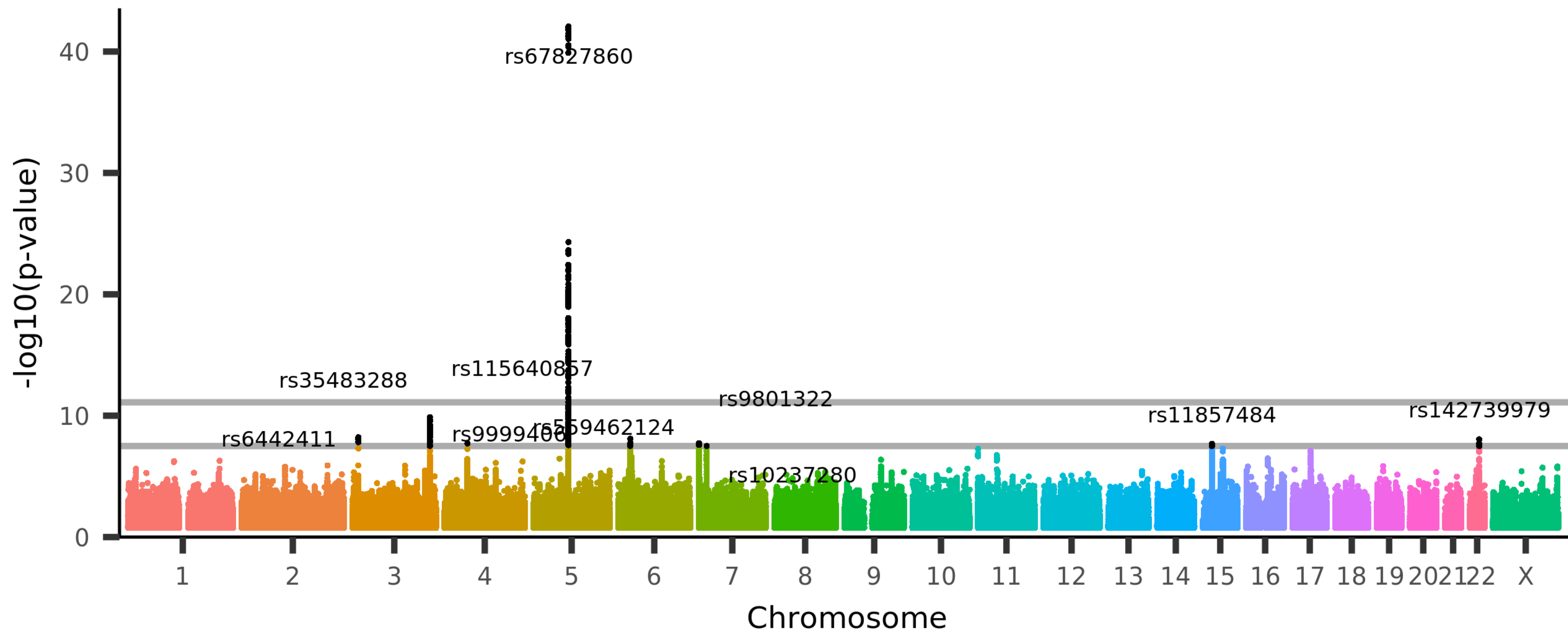

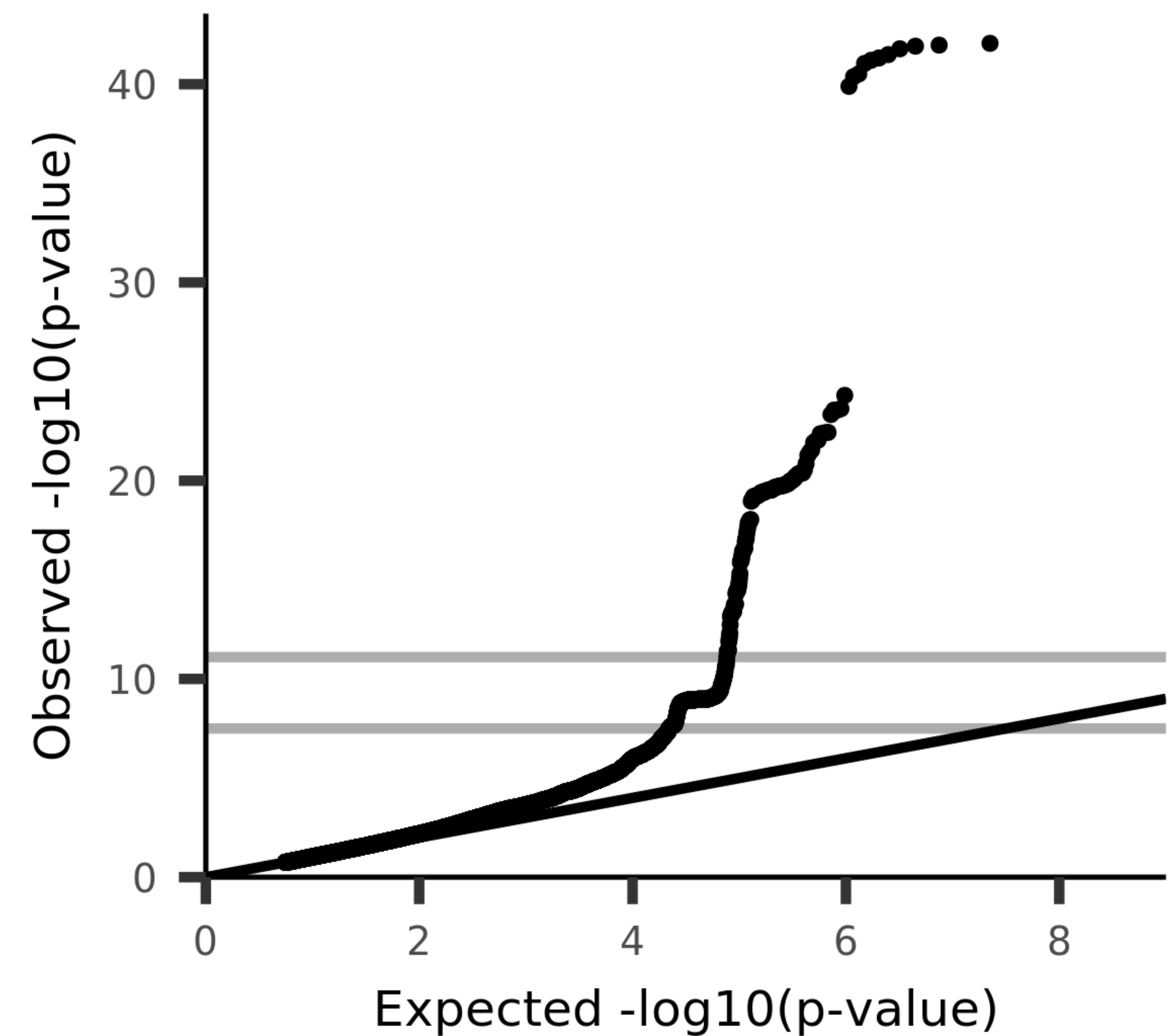

UKB\_ID 25609, (IDP\_dMRI\_ProbtrackX\_L2\_ifo\_r)  
Weighted-mean L2 in tract right inferior fronto-occipital fasciculus (from dMRI data)