V1847



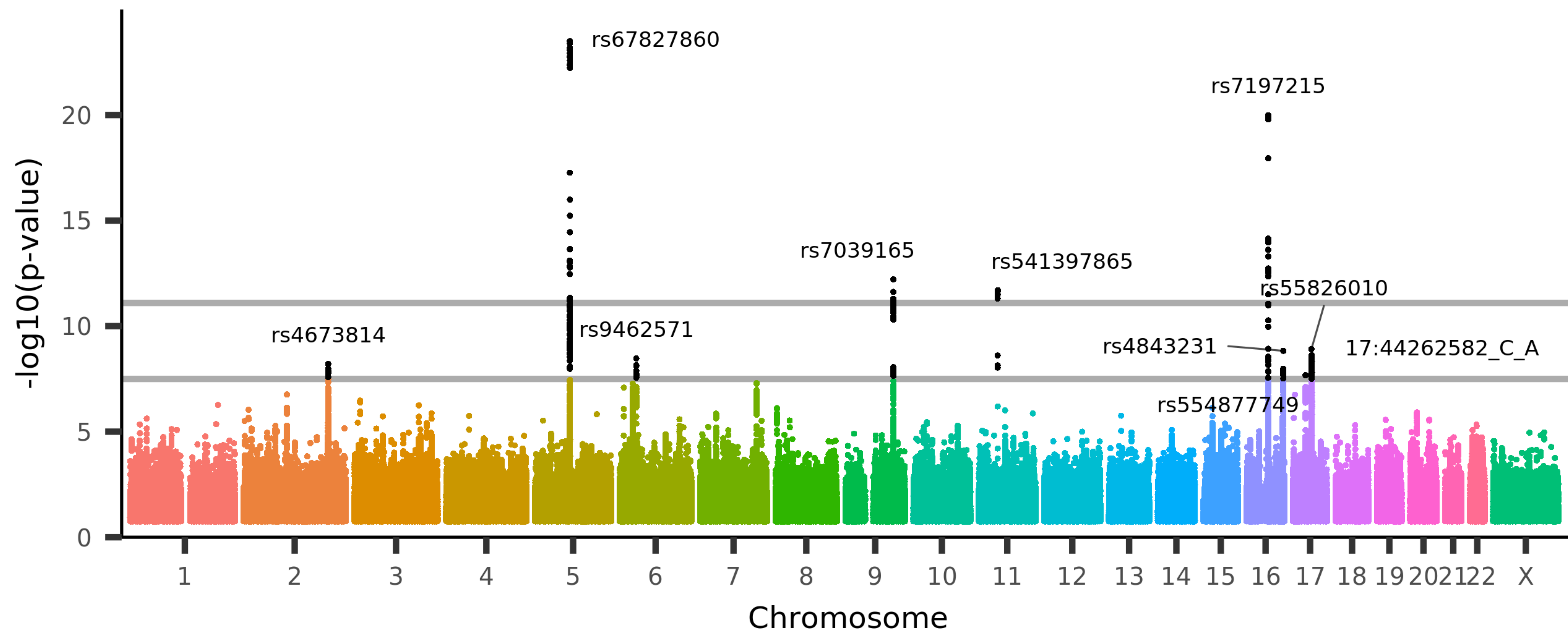

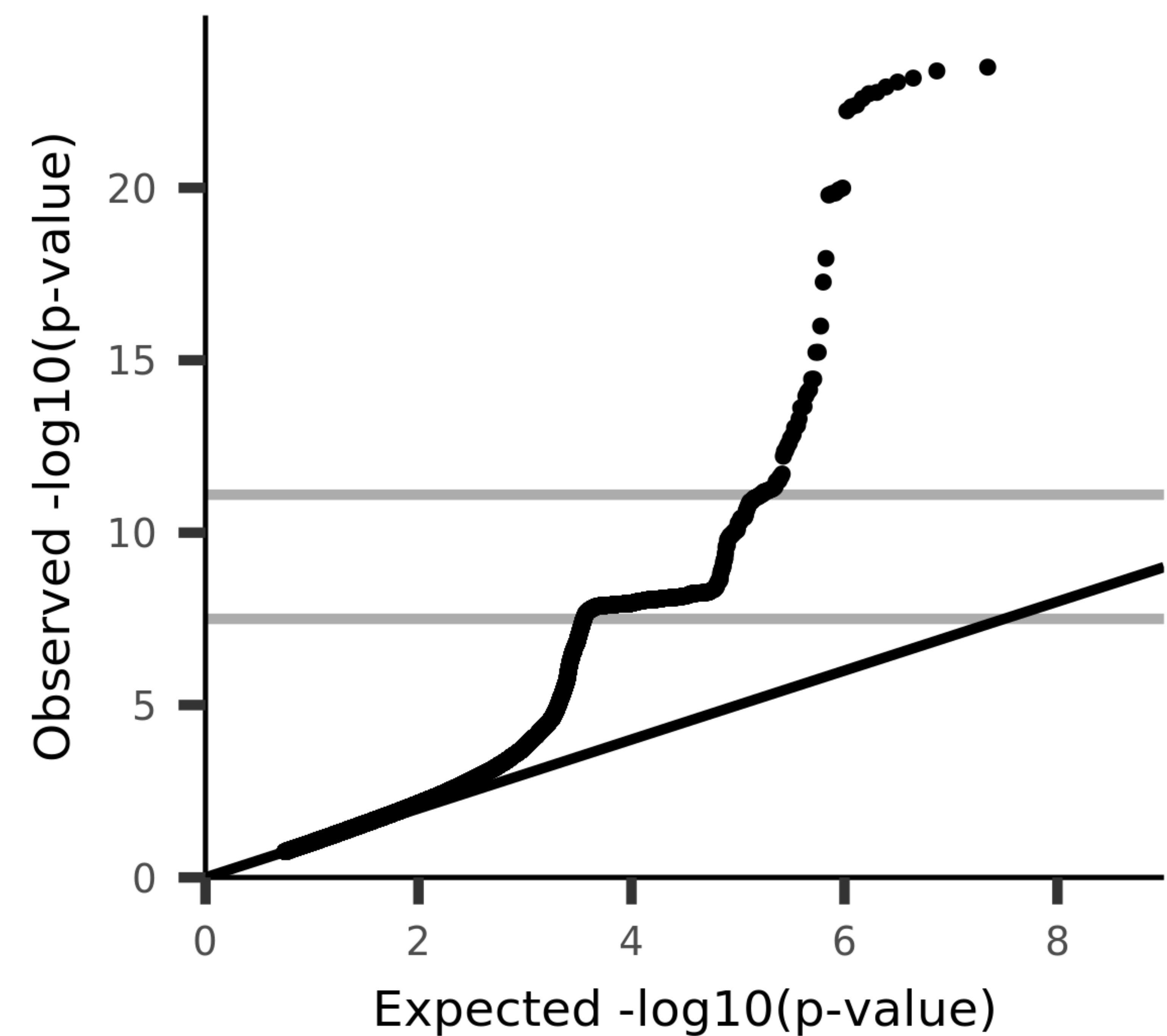

UKB\_ID 25595, (IDP\_dMRI\_ProbtrackX\_L1\_unc\_r)  
Weighted-mean L1 in tract right uncinate fasciculus (from dMRI data)