V1838



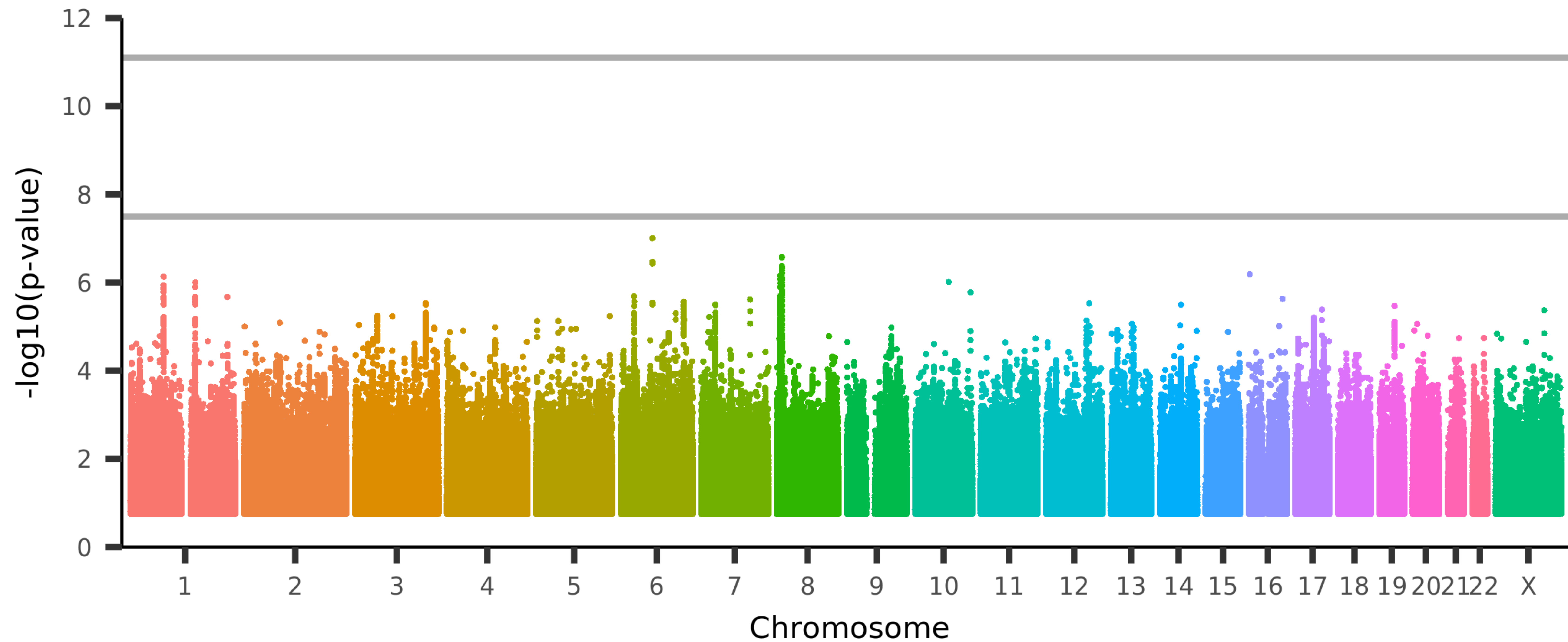

UKB_ID 25586, (IDP_dMRI_ProbtrackX_L1_ml_l)
Weighted-mean L1 in tract left medial lemniscus (from dMRI data)

