V1833



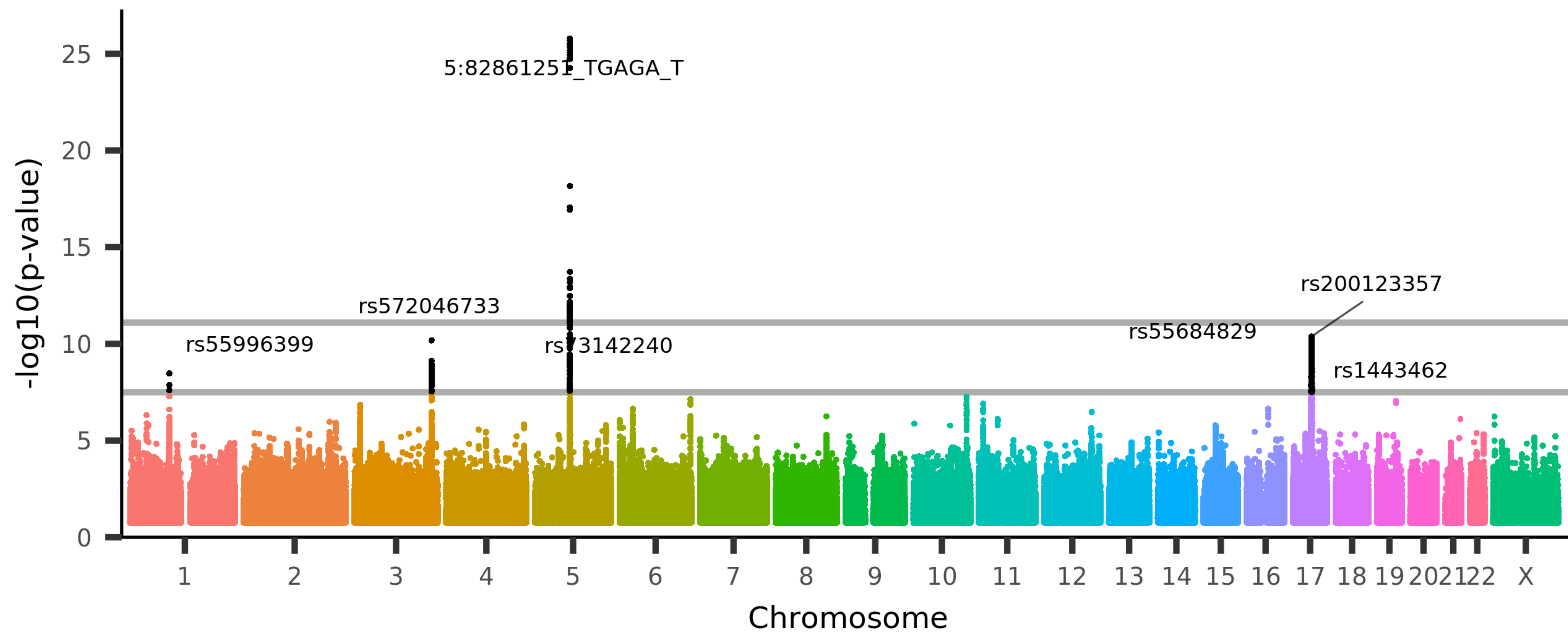

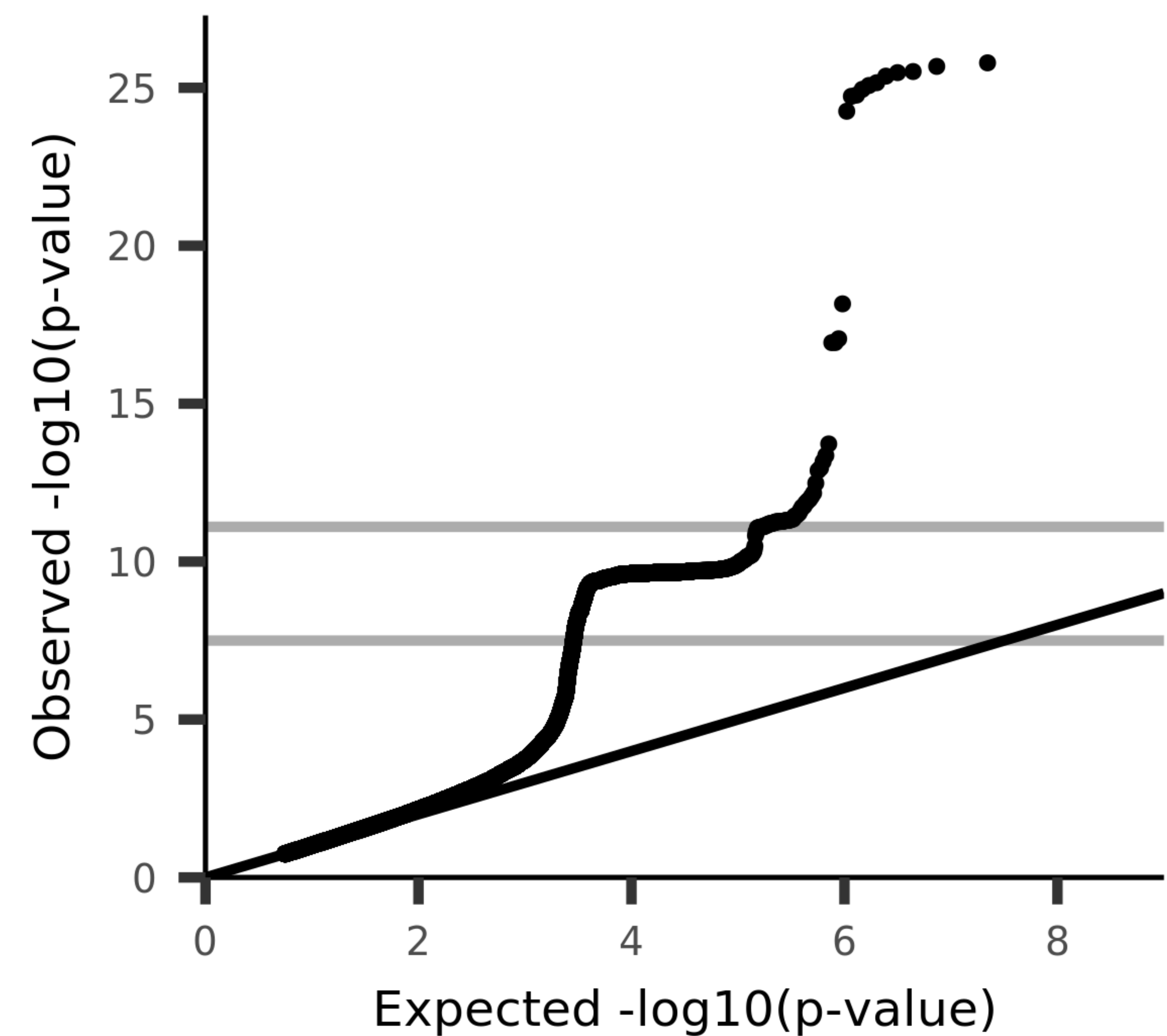

UKB_ID 25581, (IDP_dMRI_ProbtrackX_L1_ifo_I)
Weighted-mean L1 in tract left inferior fronto-occipital fasciculus (from dMRI data)