V1811



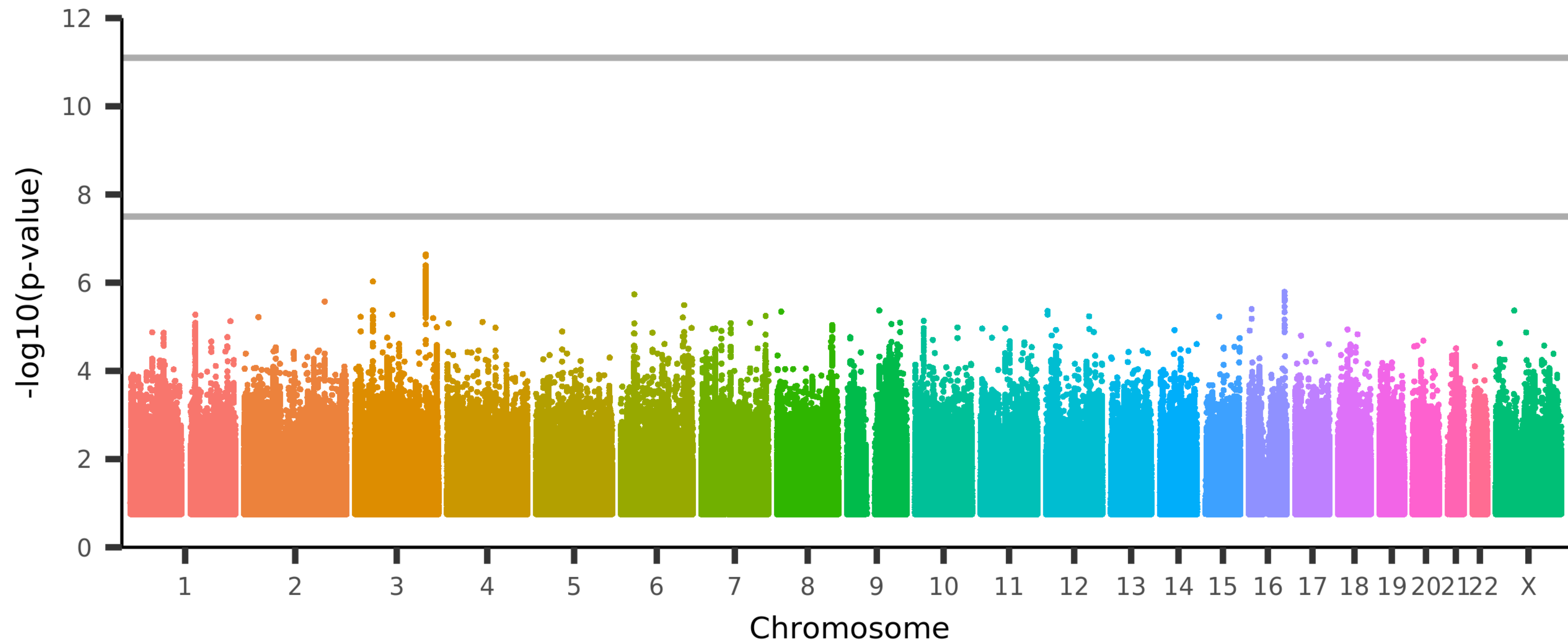

UKB\_ID 25532, (IDP\_dMRI\_ProbtrackX\_MD\_ml\_I)  
Weighted-mean MD (mean diffusivity) in tract left medial lemniscus (from dMRI data)

