V1806



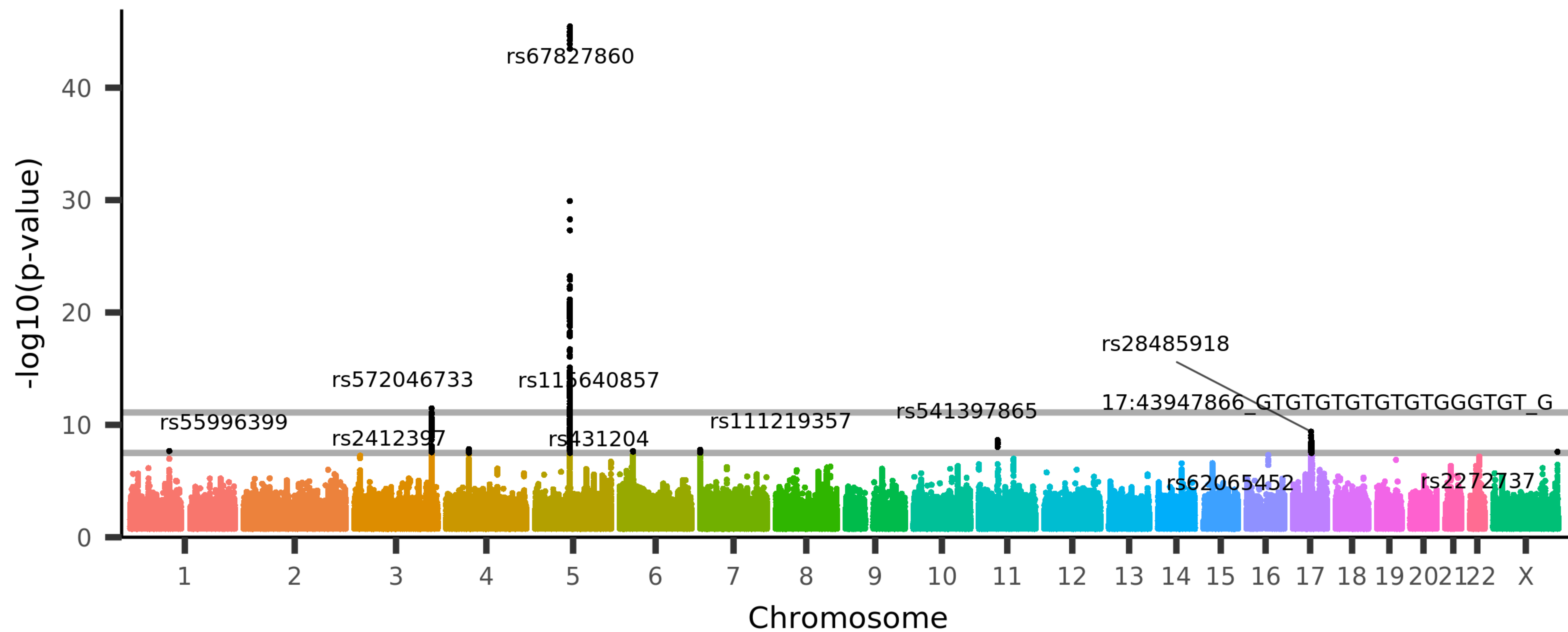

UKB_ID 25527, (IDP_dMRI_ProbtrackX_MD_ifo_I)

Weighted-mean MD (mean diffusivity) in tract left inferior fronto-occipital fasciculus (from dMRI data)

