V1645



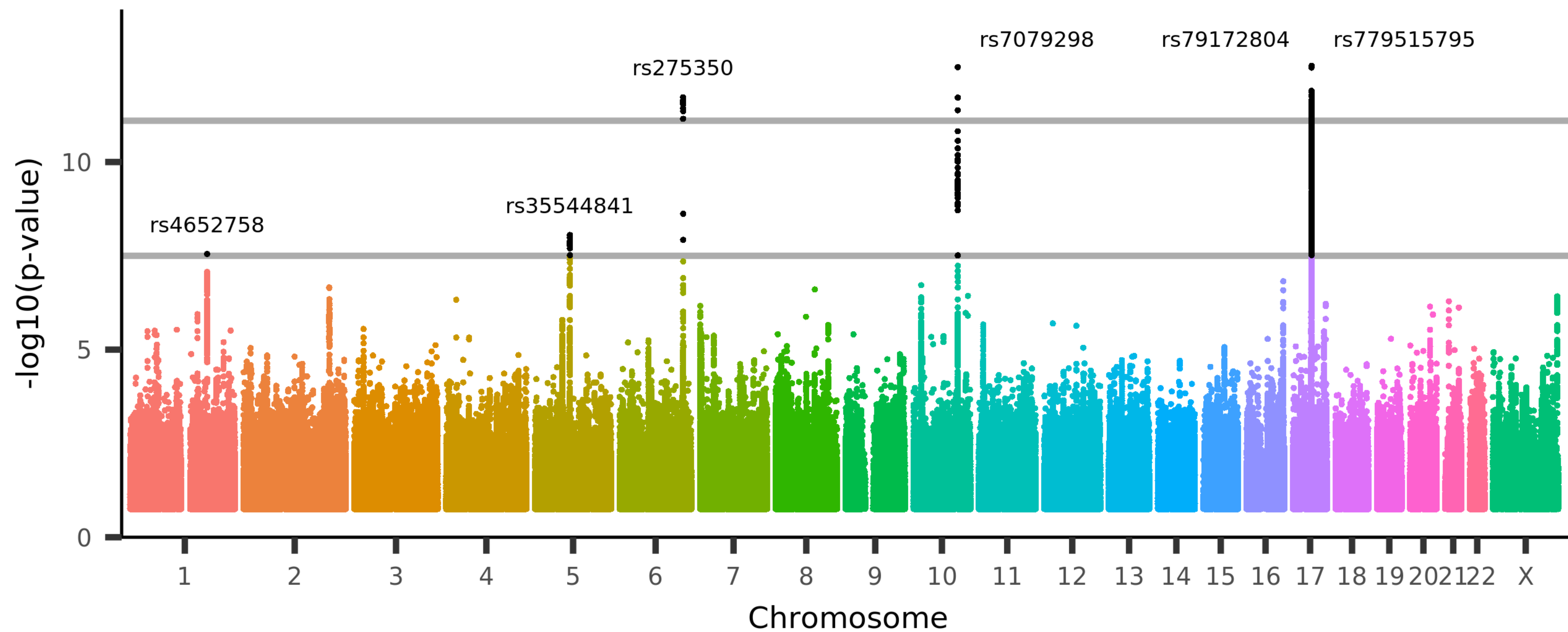

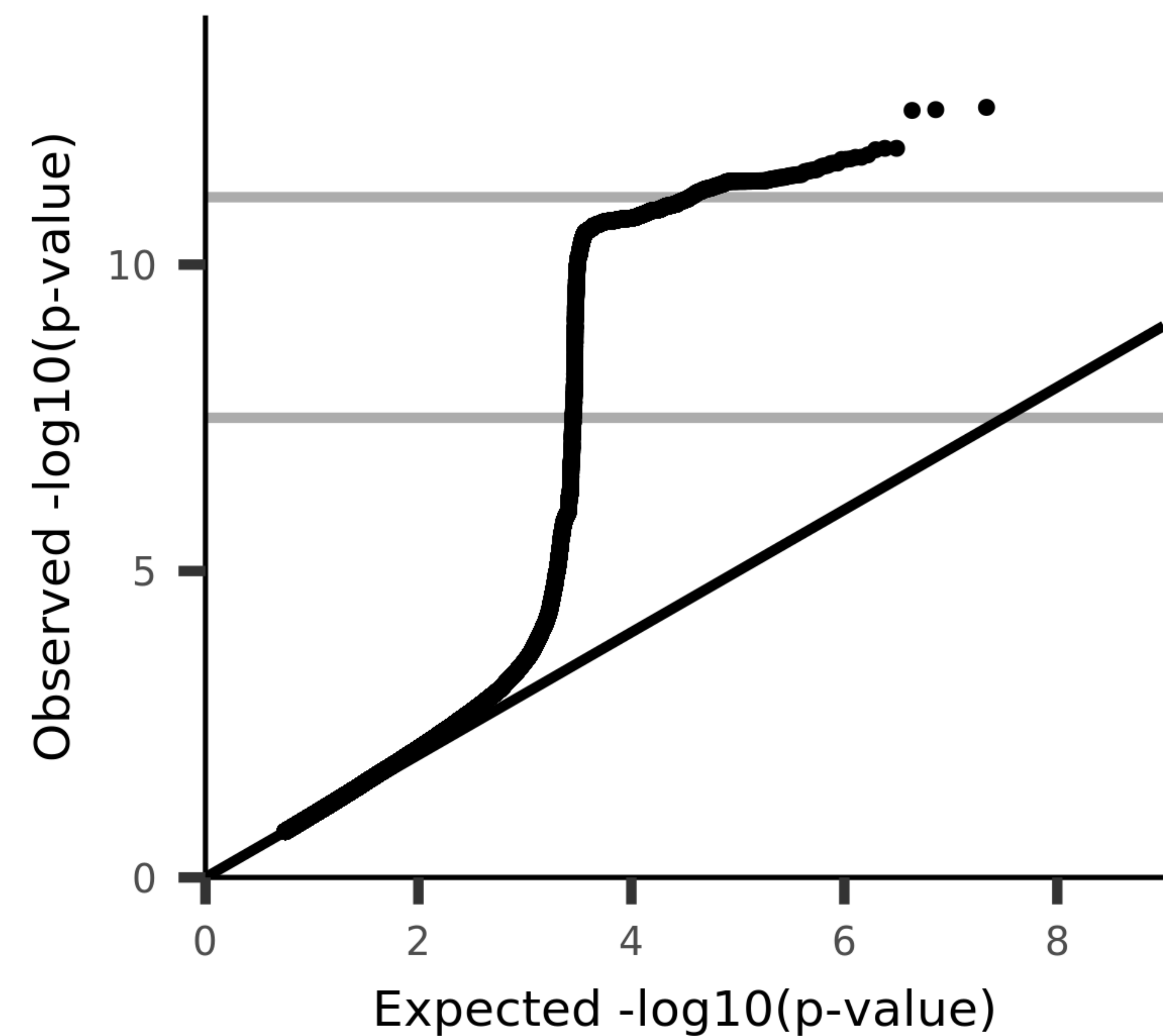

UKB_ID 25147, (IDP_dMRI_TBSS_MD_Superior_fronto-occipital_fasciculus_L)
Mean MD (mean diffusivity) in superior fronto-occipital fasciculus (left) on FA (fractional anisotropy) skeleton (from dMRI data)