V1644



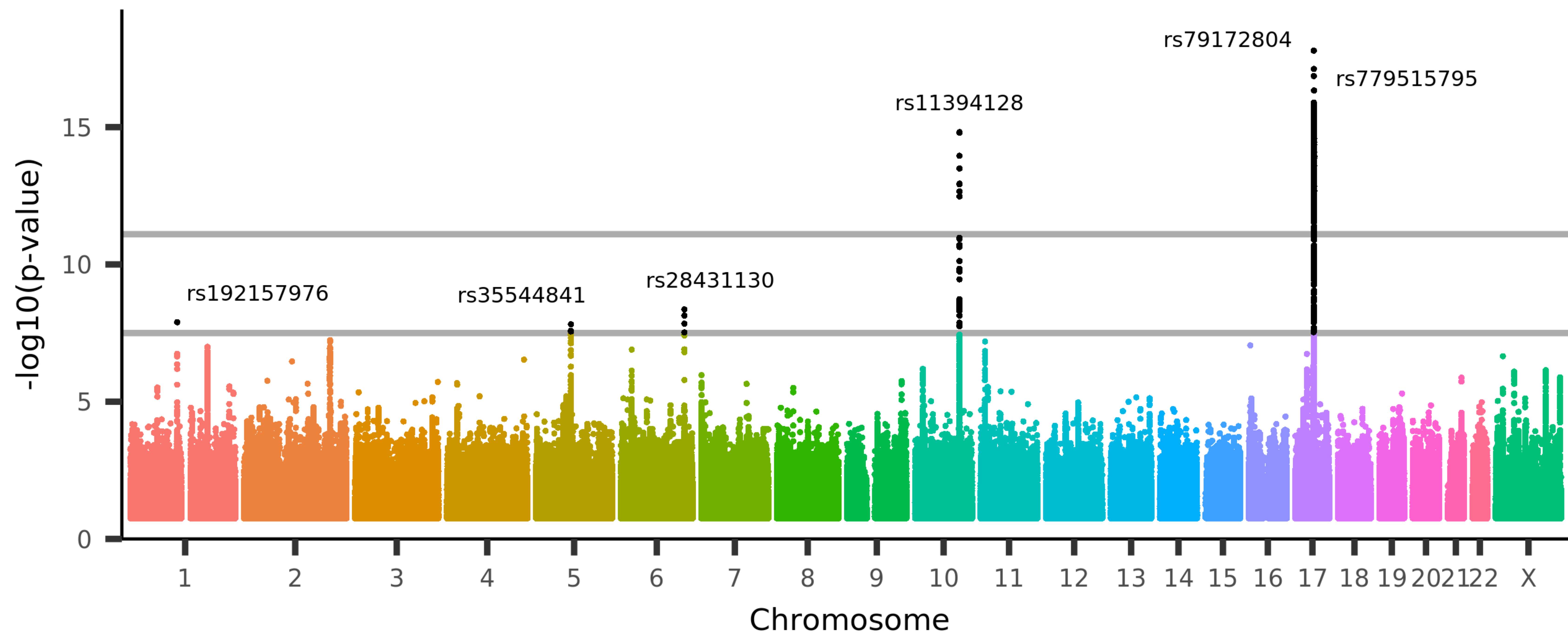

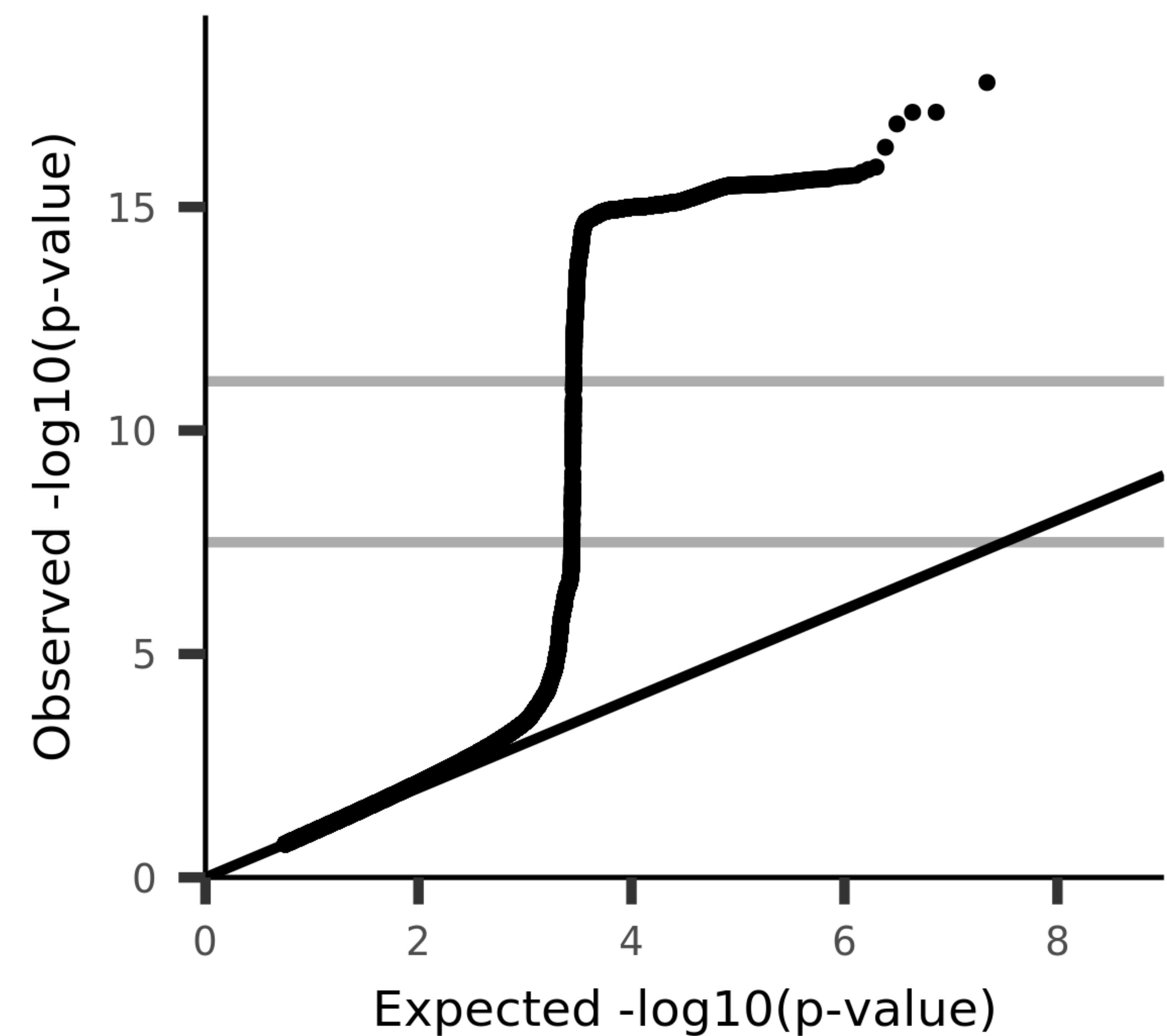

UKB\_ID 25146, (IDP\_dMRI\_TBSS\_MD\_Superior\_fronto-occipital\_fasciculus\_R)  
Mean MD (mean diffusivity) in superior fronto-occipital fasciculus (right) on FA (fractional anisotropy) skeleton (from dMRI data)