V1621



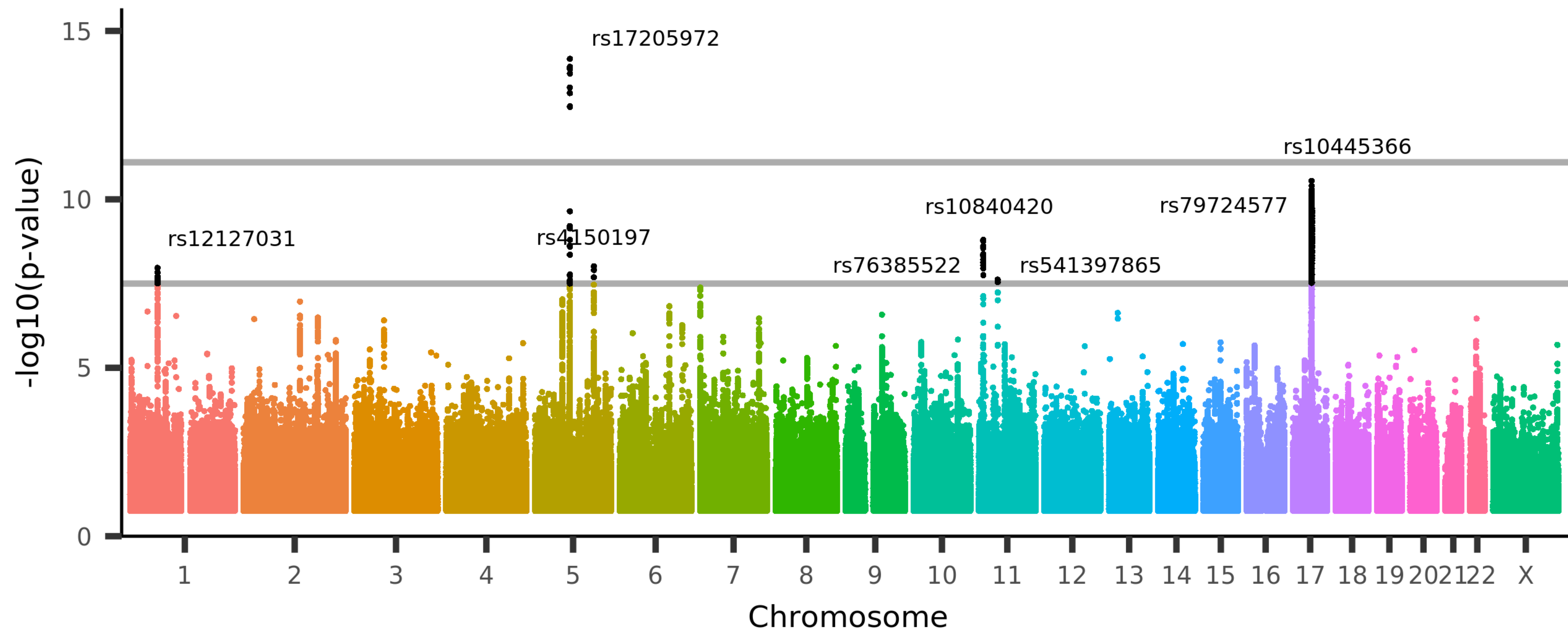

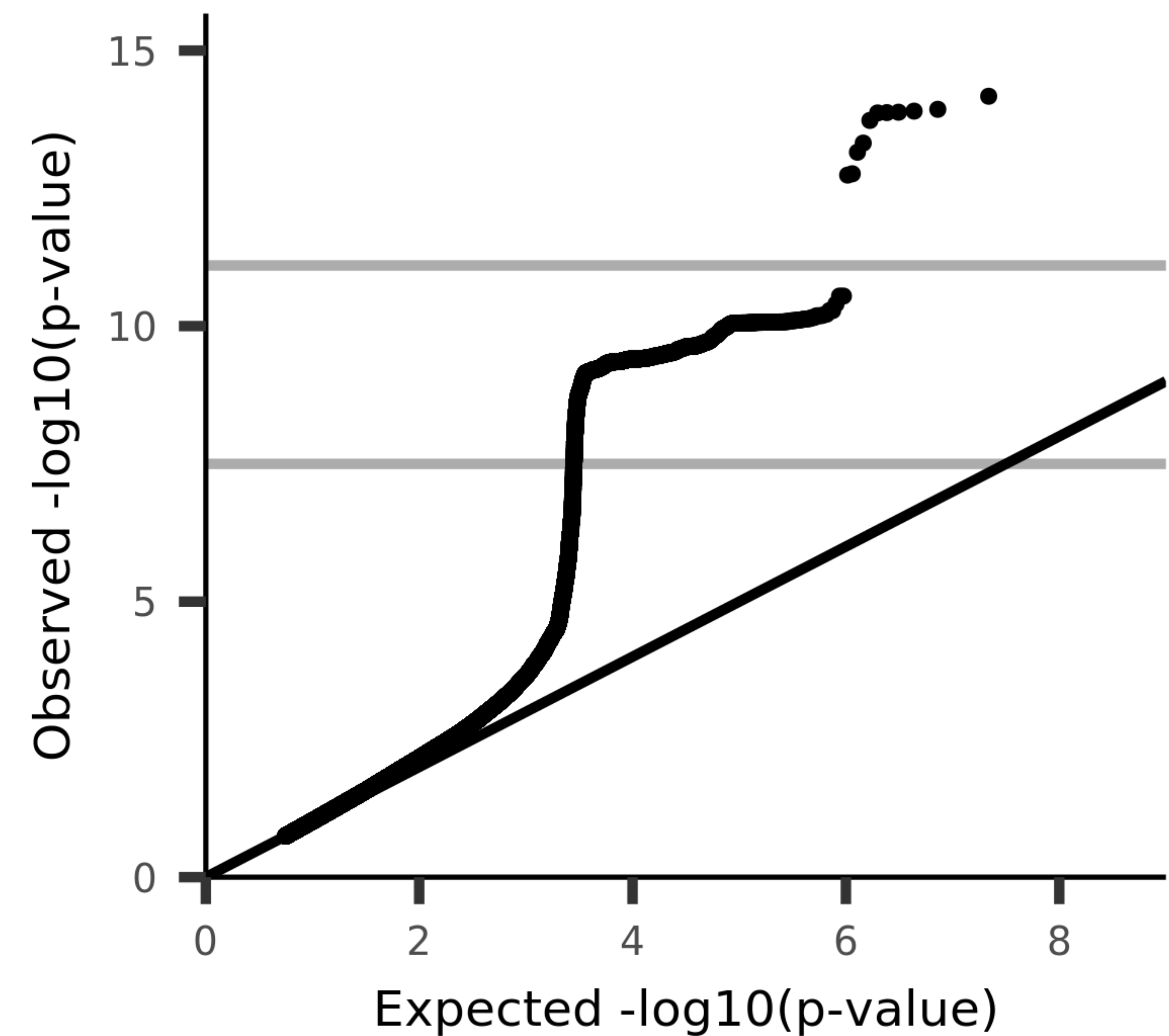

UKB_ID 25123, (IDP_dMRI_TBSS_MD_Posterior_limb_of_internal_capsule_L)
Mean MD (mean diffusivity) in posterior limb of internal capsule (left) on FA (fractional anisotropy) skeleton (from dMRI data)