V1596



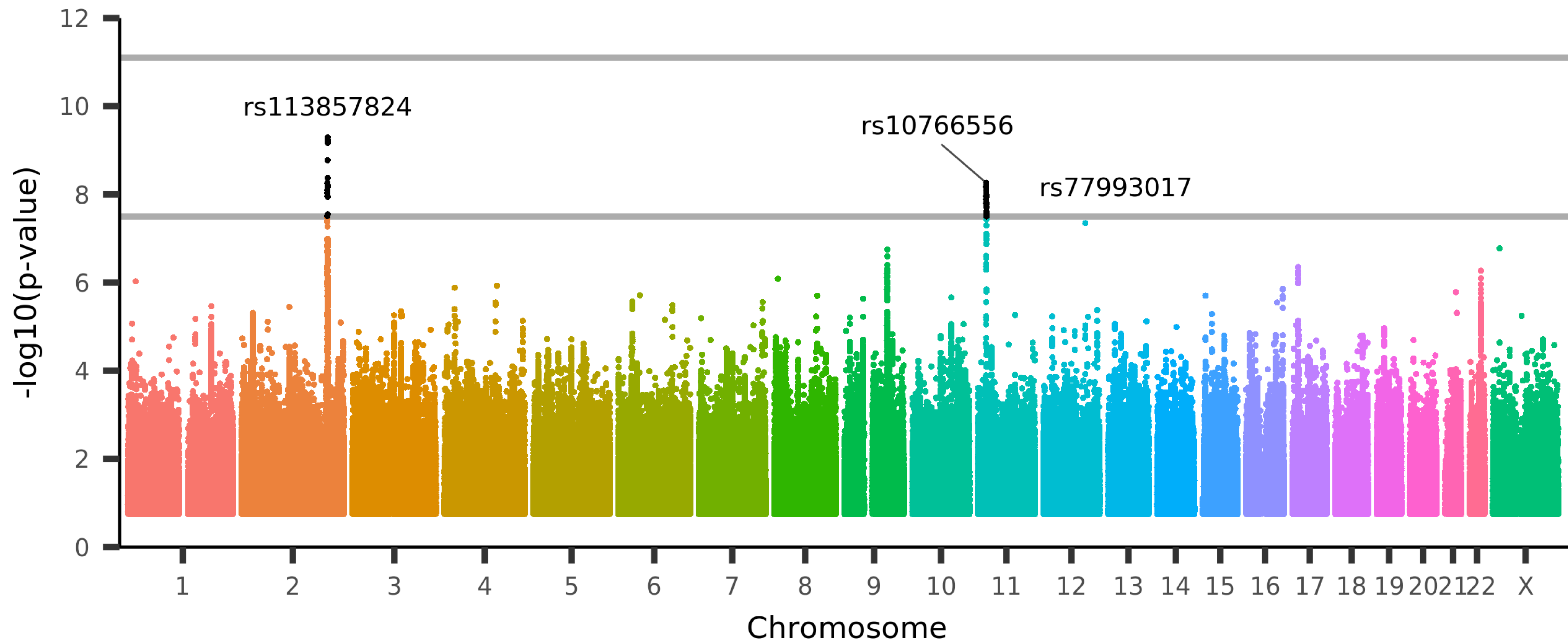

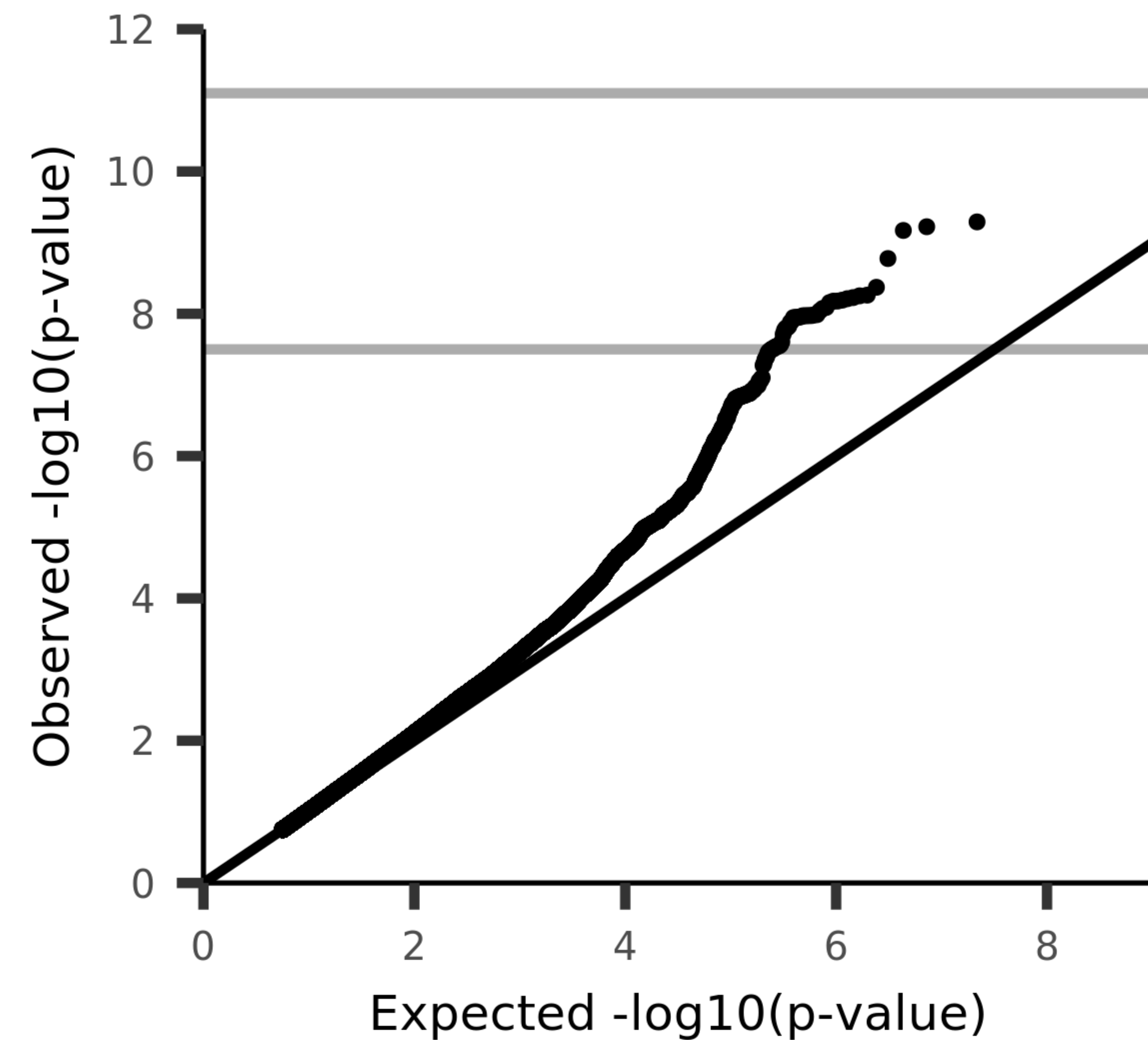

UKB\_ID 25563, (IDP\_dMRI\_ProbtrackX\_MO\_slf\_I)

Weighted-mean MO (diffusion tensor mode) in tract left superior longitudinal fasciculus (from dMRI data)