V1593



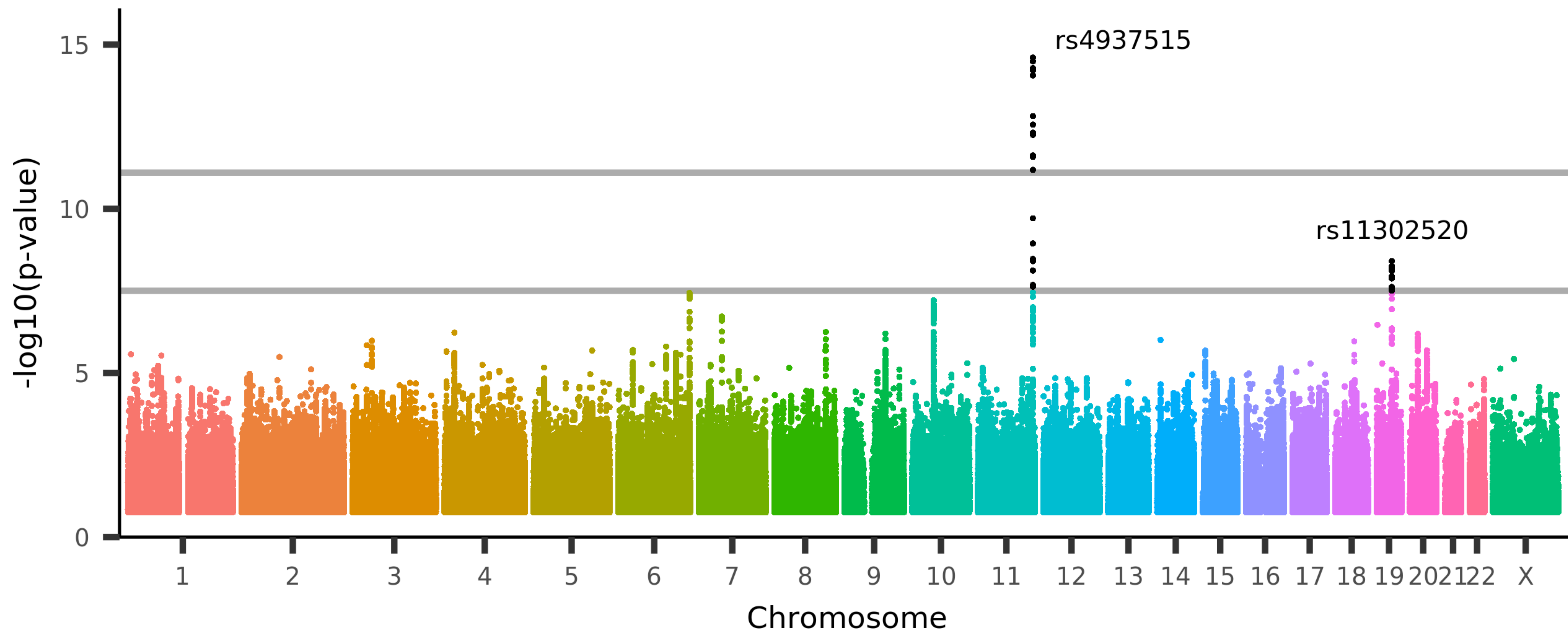

UKB_ID 25560, (IDP_dMRI_ProbtrackX_MO_ml_r)
Weighted-mean MO (diffusion tensor mode) in tract right medial lemniscus (from dMRI data)

