V1581



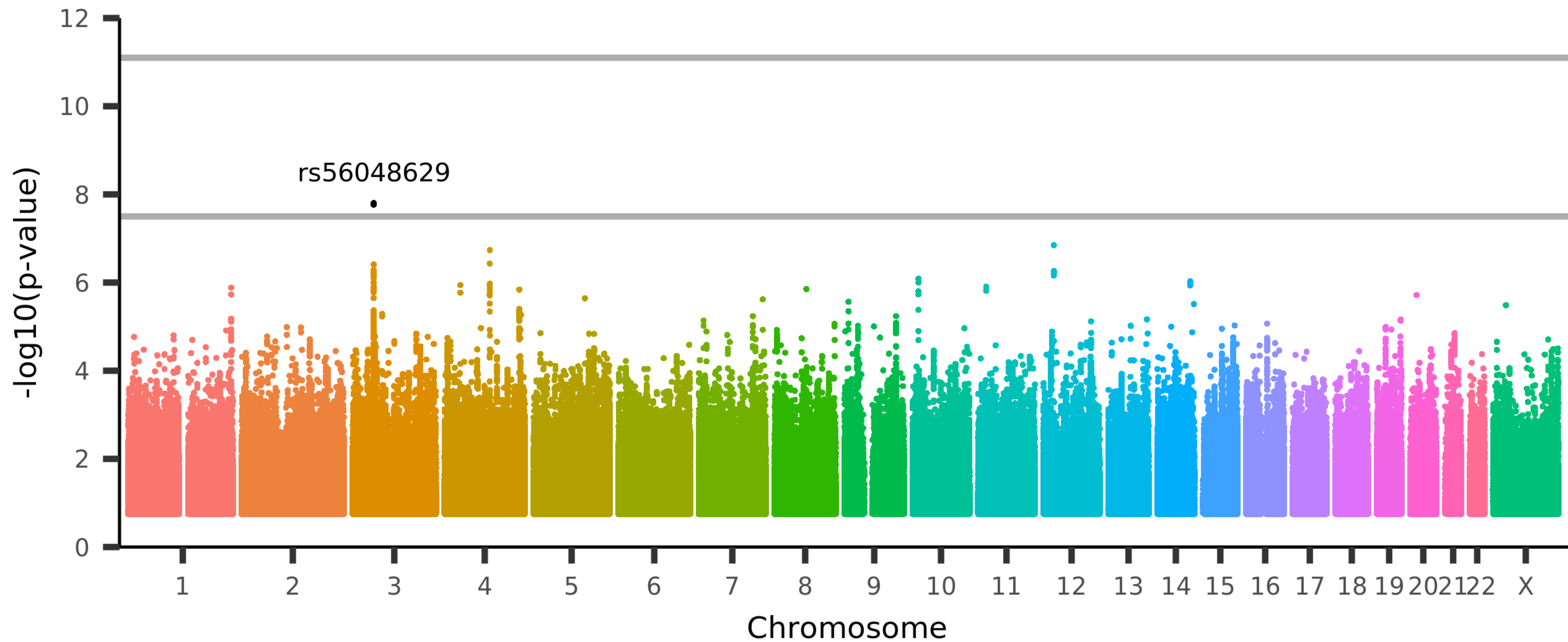

UKB_ID 25548, (IDP_dMRI_ProbtrackX_MO_cgh_I)
Weighted-mean MO (diffusion tensor mode) in tract left parahippocampal part of cingulum (from dMRI data)

