V1569



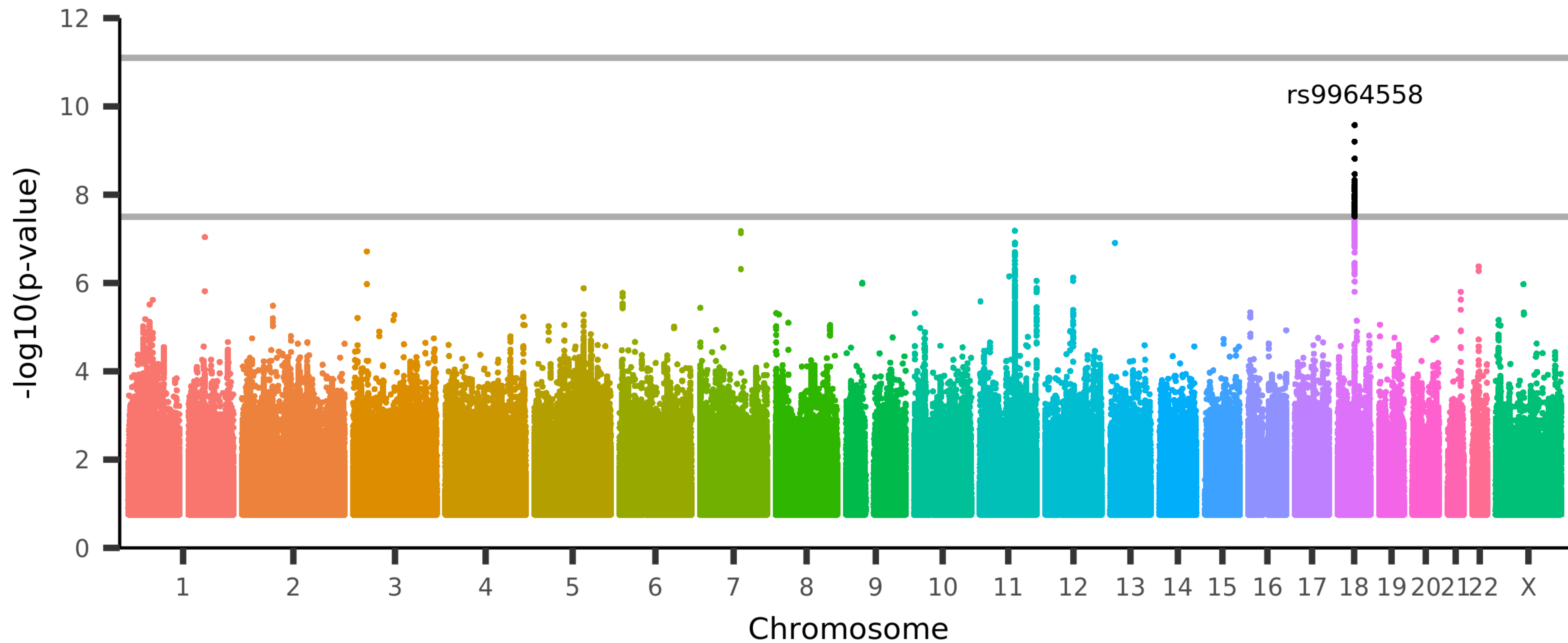

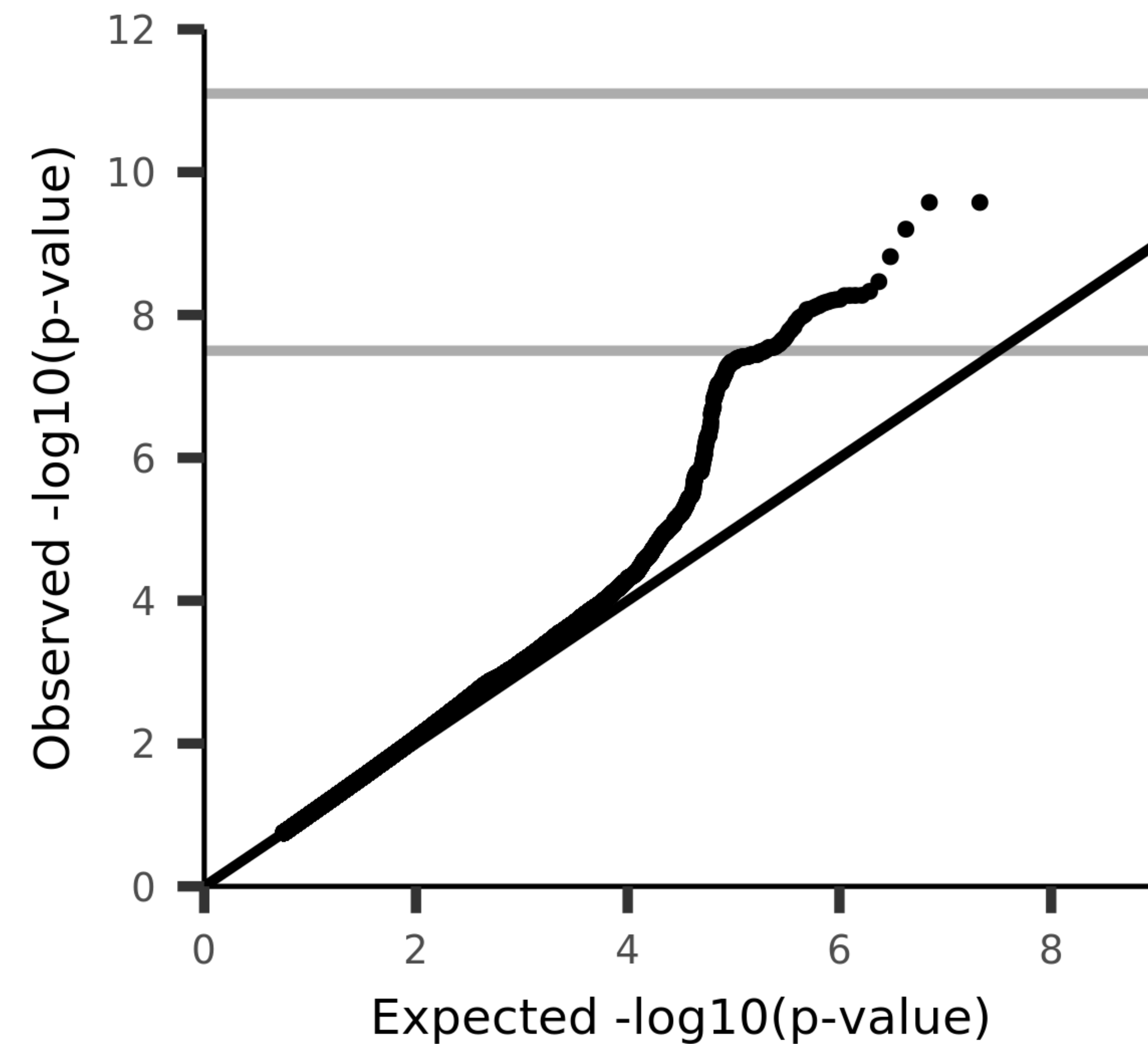

UKB_ID 25194, (IDP_dMRI_TBSS_MO_Superior_fronto-occipital_fasciculus_R)

Mean MO (diffusion tensor mode) in superior fronto-occipital fasciculus (right) on FA (fractional anisotropy) skeleton (from dMRI data)