V1460



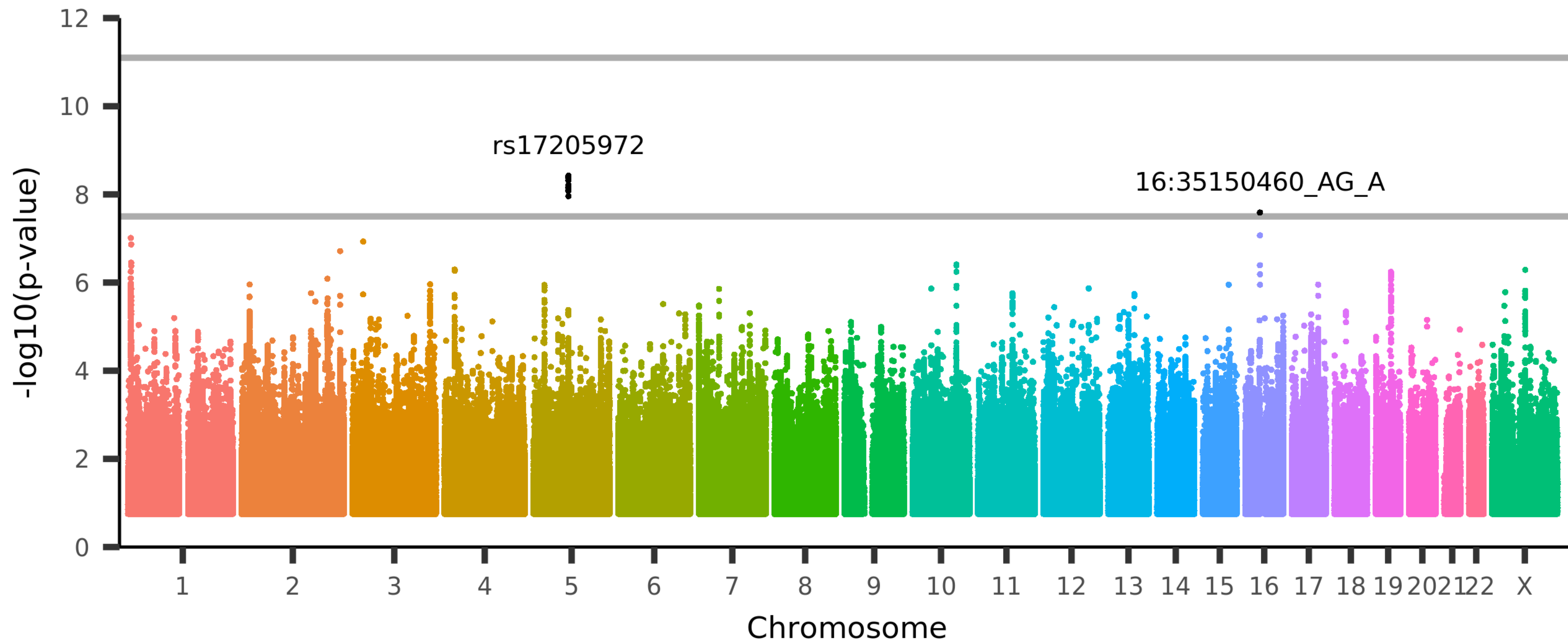

UKB_ID 25064, (IDP_dMRI_TBSS_FA_Medial_lemniscus_R)
Mean FA (fractional anisotropy) in medial lemniscus (right) on FA skeleton (from dMRI data)

