V0036



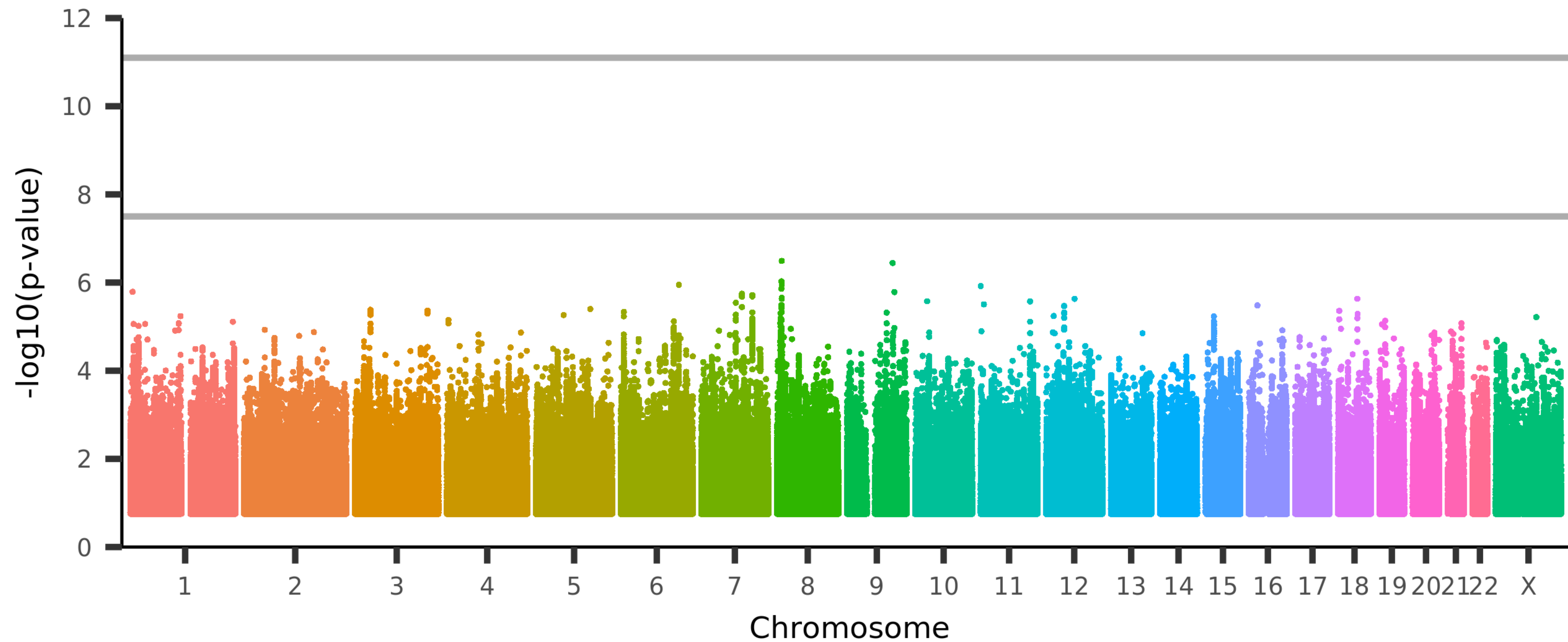

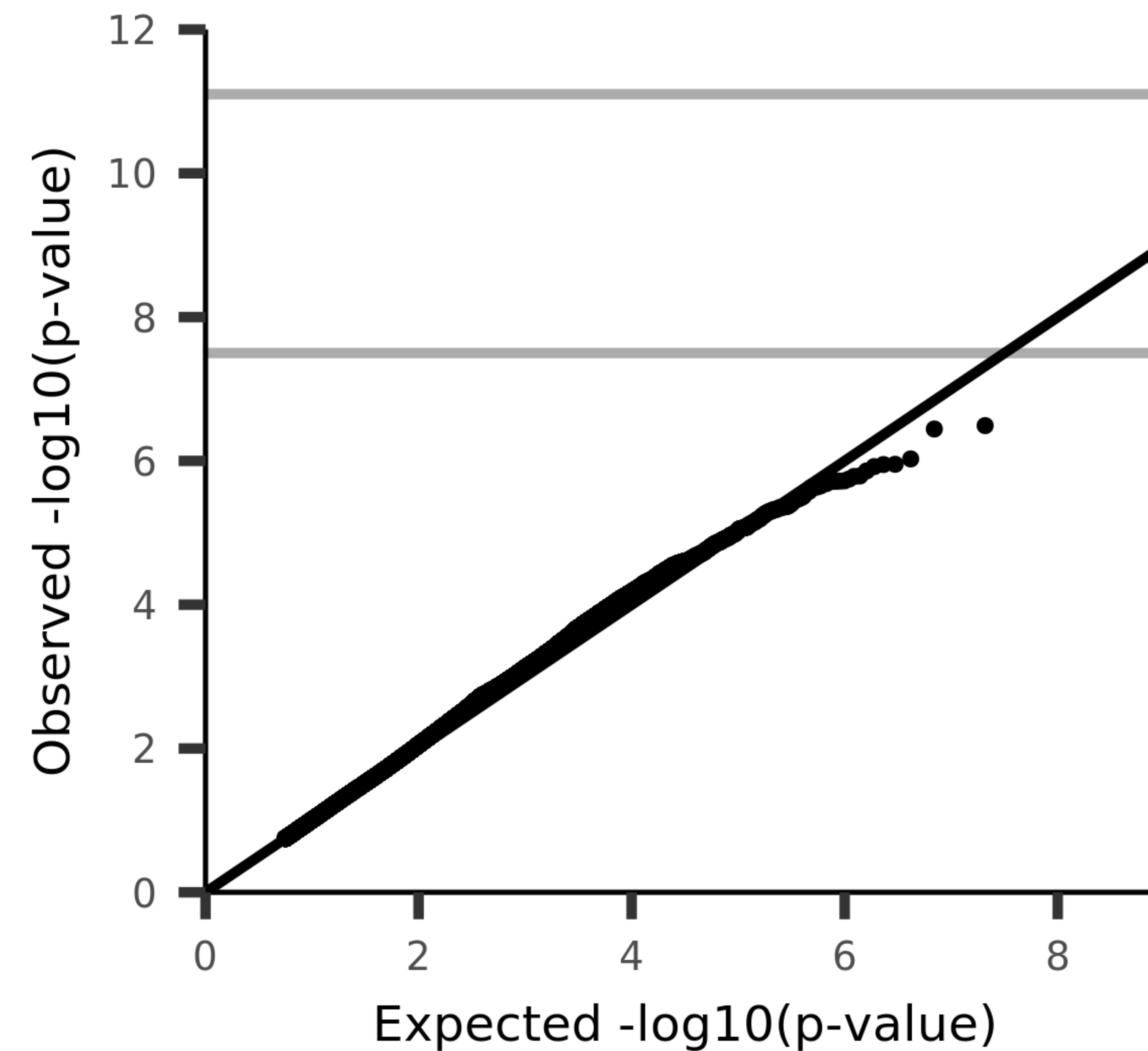

UKB_ID 25792, (IDP_T1_FAST_ROIs_L_inf_front_gyrus_parsop)
Volume of grey matter in Left Inferior Frontal Gyrus, pars opercularis