V1896



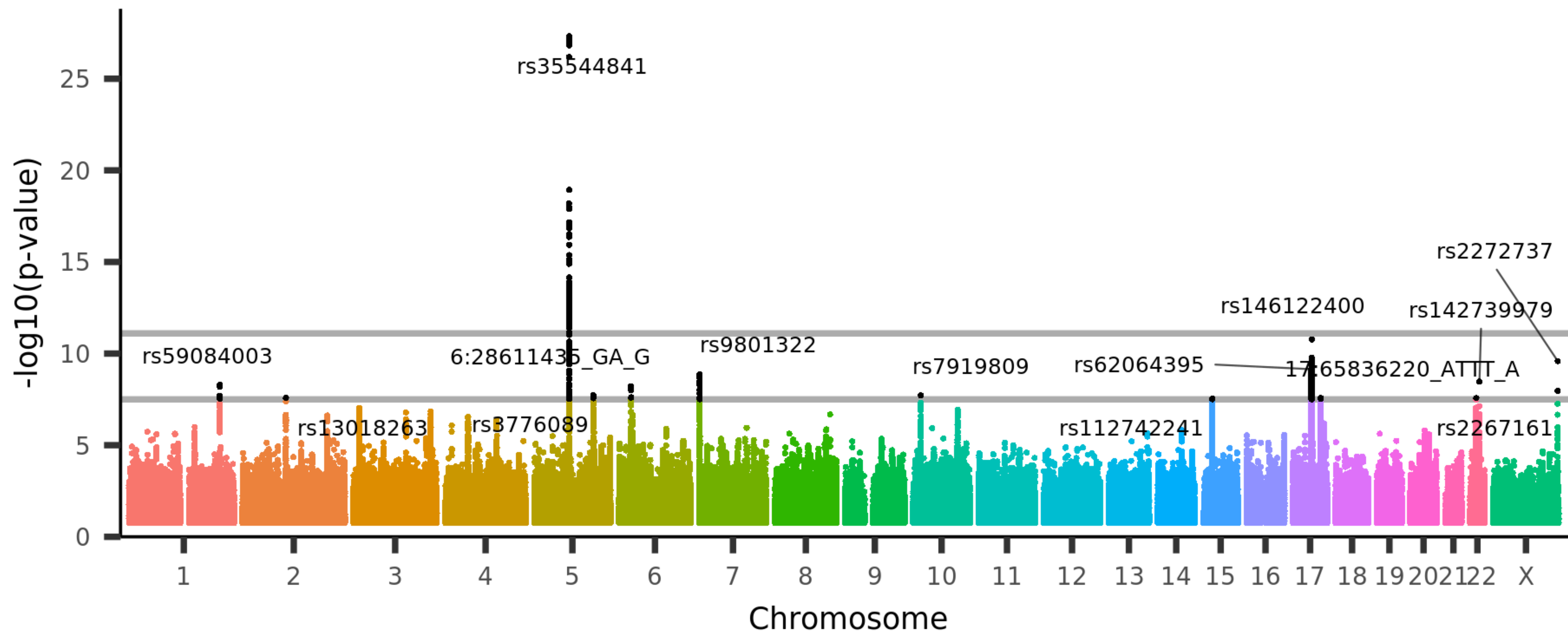

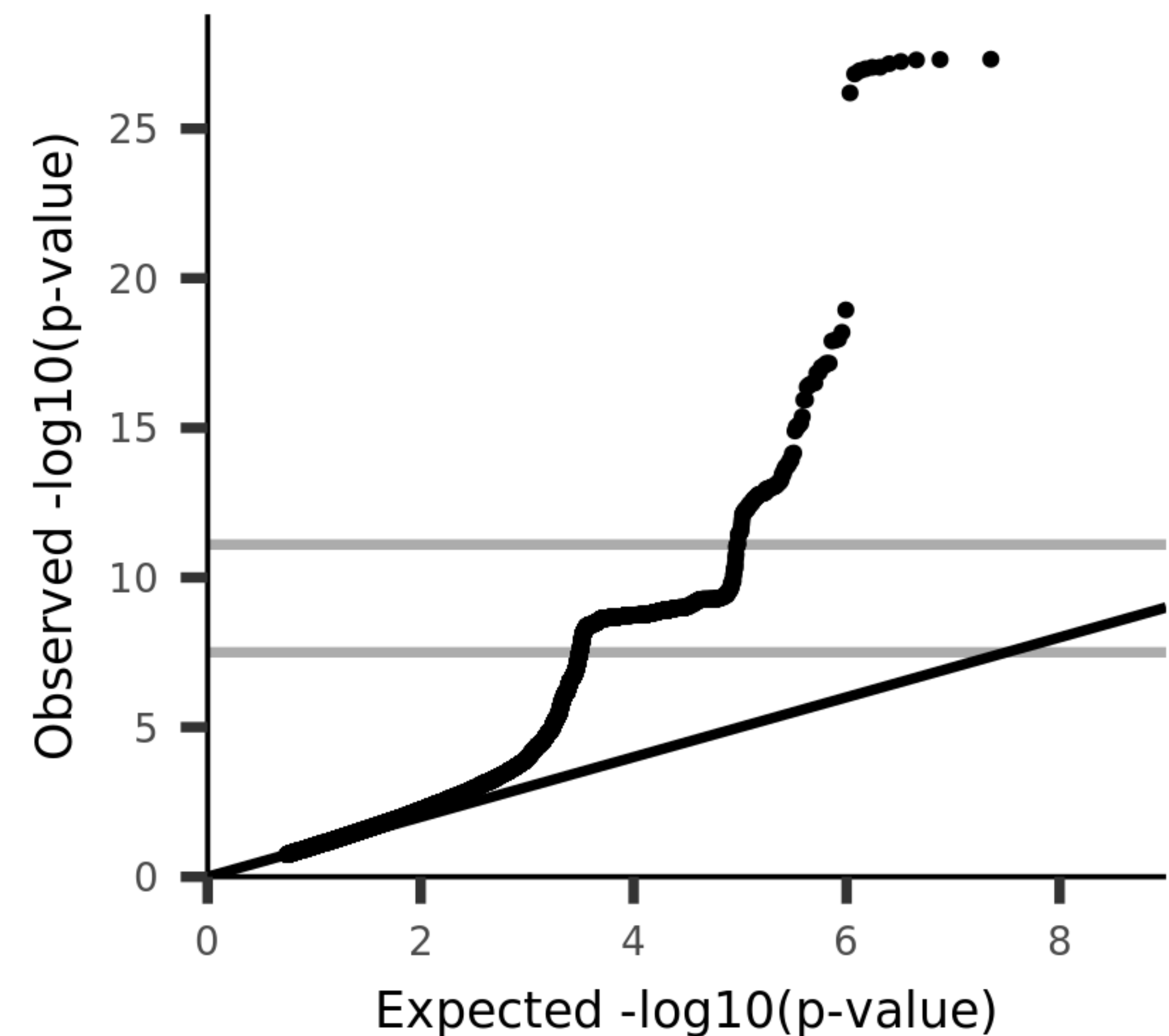

UKB_ID 25644, (IDP_dMRI_ProbtrackX_L3_slf_I)
Weighted-mean L3 in tract left superior longitudinal fasciculus (from dMRI data)